

VU Research Portal

POMT2 mutations cause alpha-dystroglycan hypoglycosylation and Walker-Warburg syndrome

van Reeuwijk, J.; Janssen, M.H.M.; van den Elzen, C.; de Beltran-Valero Bernabe, D.; Sabatelli, P.; Merlini, L.; Boon, ME; Scheffer, H.; Brockington, M.; Muntoni, F.; Huynen, M.; Verrips, A.; Walsh, C.E.; Barth, P.G.; Brunner, H.G.; van Bokhoven, H.

published in

Journal of Medical Genetics
2005

DOI (link to publisher)

[10.1136/jmg.2005.031963](https://doi.org/10.1136/jmg.2005.031963)

document version

Publisher's PDF, also known as Version of record

[Link to publication in VU Research Portal](#)

citation for published version (APA)

van Reeuwijk, J., Janssen, M. H. M., van den Elzen, C., de Beltran-Valero Bernabe, D., Sabatelli, P., Merlini, L., Boon, ME., Scheffer, H., Brockington, M., Muntoni, F., Huynen, M., Verrips, A., Walsh, C. E., Barth, P. G., Brunner, H. G., & van Bokhoven, H. (2005). POMT2 mutations cause alpha-dystroglycan hypoglycosylation and Walker-Warburg syndrome. *Journal of Medical Genetics*, 42(12), 907-12.
<https://doi.org/10.1136/jmg.2005.031963>

General rights

Copyright and moral rights for the publications made accessible in the public portal are retained by the authors and/or other copyright owners and it is a condition of accessing publications that users recognise and abide by the legal requirements associated with these rights.

- Users may download and print one copy of any publication from the public portal for the purpose of private study or research.
- You may not further distribute the material or use it for any profit-making activity or commercial gain
- You may freely distribute the URL identifying the publication in the public portal ?

Take down policy

If you believe that this document breaches copyright please contact us providing details, and we will remove access to the work immediately and investigate your claim.

E-mail address:

vuresearchportal.ub@vu.nl

ORIGINAL ARTICLE

POMT2 mutations cause α -dystroglycan hypoglycosylation and Walker-Warburg syndrome

J van Reeuwijk, M Janssen, C van den Elzen, D Beltran-Valero de Bernabé, P Sabatelli, L Merlini, M Boon, H Scheffer, M Brockington, F Muntoni, M A Huynen, A Verrips, C A Walsh, P G Barth, H G Brunner, H van Bokhoven



J Med Genet 2005;42:907–912. doi: 10.1136/jmg.2005.031963

See end of article for authors' affiliations

Correspondence to:
Dr H van Bokhoven,
Department of Human
Genetics 417, Radboud
University Nijmegen
Medical Centre, Box 9101,
6500 HB Nijmegen,
Netherlands; H.
vanBokhoven@antrg.
umcn.nl

Received 12 February 2005
Revised version received
18 April 2005
Accepted for publication
20 April 2005
Published Online First
13 May 2005

Background: Walker-Warburg syndrome (WWS) is an autosomal recessive condition characterised by congenital muscular dystrophy, structural brain defects, and eye malformations. Typical brain abnormalities are hydrocephalus, lissencephaly, agenesis of the corpus callosum, fusion of the hemispheres, cerebellar hypoplasia, and neuronal overmigration, which causes a cobblestone cortex. Ocular abnormalities include cataract, microphthalmia, buphthalmos, and Peters anomaly. WWS patients show defective O-glycosylation of α -dystroglycan (α -DG), which plays a key role in bridging the cytoskeleton of muscle and CNS cells with extracellular matrix proteins, important for muscle integrity and neuronal migration. In 20% of the WWS patients, hypoglycosylation results from mutations in either the protein O-mannosyltransferase 1 (*POMT1*), *fukutin*, or *fukutin related protein (FKRP)* genes. The other genes for this highly heterogeneous disorder remain to be identified.

Objective: To look for mutations in *POMT2* as a cause of WWS, as both *POMT1* and *POMT2* are required to achieve protein O-mannosyltransferase activity.

Methods: A candidate gene approach combined with homozygosity mapping.

Results: Homozygosity was found for the *POMT2* locus at 14q24.3 in four of 11 consanguineous WWS families. Homozygous *POMT2* mutations were present in two of these families as well as in one patient from another cohort of six WWS families. Immunohistochemistry in muscle showed severely reduced levels of glycosylated α -DG, which is consistent with the postulated role for *POMT2* in the O-mannosylation pathway.

Conclusions: A fourth causative gene for WWS was uncovered. These genes account for approximately one third of the WWS cases. Several more genes are anticipated, which are likely to play a role in glycosylation of α -DG.

Walker-Warburg syndrome (WWS) is a congenital disorder characterised by multiple anomalies of the brain, muscle, and eye. This combination of malformations is also found in muscle-eye-brain disease (MEB) and in Fukuyama congenital muscular dystrophy (FCMD). The most severe anomalies are seen in WWS patients, especially with regard to the brain malformations. Brain malformations typical of WWS are agyria, agenesis of the corpus callosum, cerebellar vermis and septum, and occasional occipital encephalocele.^{1–3} The pathogenesis underlying WWS, MEB, FCMD, and other congenital muscular dystrophies (CMD) such as congenital muscular dystrophy 1C (MDC1C) and 1D (MDC1D) involves functional disruption of α -dystroglycan (α -DG) by mutations in genes that are involved in O-mannosylation of this protein.^{4–10} The O-linked carbohydrate chains of α -DG are an important component of the dystrophin glycoprotein complex which mediates the interaction between the extracellular matrix and the cytoskeleton of muscle cells and neurones.^{11–15} A common O-mannosyl glycan structure found on α -DG is NeuAc α 2-3Gal β 1-4GlcNAc β 1-2Man-Ser/Thr.^{16, 17} The first step in the synthesis of this glycan structure takes place in the endoplasmic reticulum by one or more proteins from a family of well conserved protein O-mannosyltransferases (PMTs). These proteins catalyse the transfer of a mannose from dolichyl phosphate activated mannose to serine or threonine residues of secretory proteins. In yeast, a family of seven PMTs (Pmt1p to Pmt7p) are known. Double and triple mutants of the PMTs in yeast indicate that proper

O-mannosylation is required for its cell wall rigidity and cell integrity.¹⁸ In *Drosophila* and human there are only two orthologues: *POMT1* and *POMT2*.¹⁶ RNAi knockdown of either *POMT1* or *POMT2* in *Drosophila* causes a rotation of the abdomen by 30–60°, demonstrating the requirement of both *POMT1* and *POMT2* for normal muscle development in the fly.¹⁹ No embryonic nervous system or eye abnormalities were observed for *POMT1* knockouts.²⁰ In addition, it has been shown that in humans *POMT1* and *POMT2* are also both required for O-mannosyltransferase activity.^{19, 21} Previously we have shown that mutations in either *POMT1*, *FCMD*, or *FKRP* result in hypoglycosylation of α -DG, giving rise to the autosomal recessive disorder WWS.^{22–24} The phenotypic similarity seen in the fly knockdown of *POMT1* and *POMT2* and the simultaneous requirement for both proteins to obtain O-mannosyltransferase in fly as well as human made us reconsider *POMT2* as candidate gene for WWS. In this study we show that *POMT2* mutations also cause WWS.

METHODS

Genetic analysis

Using standard methods we extracted DNA from peripheral blood lymphocytes. Genome-wide homozygosity mapping was carried out at our linkage facility using the 10 cM spaced

Abbreviations: α -DG, α -dystroglycan; CMD, congenital muscular dystrophy; FCMD, Fukuyama congenital muscular dystrophy; MEB, muscle-eye-brain disease; PMT, protein O-mannosyltransferase; WWS, Walker-Warburg syndrome

Table 1 Primer sequences and conditions for PCR reaction

Exon	Forward primer	Reverse primer	Product length (bp)	PCR annealing temperature (°C)
1	ggagttgcagttccctgagc	taccctcgggccaatcagag	609	58
2	ccatgctttatgaaggcatttg	tggctccagcccttaggaac	224	58
3	gcagctggagggaagttcag	ttagtgtggcccccagggttc	235	58
4	tcatcaggtccctgtcttaaatg	gggcccttgaaatgtactgatttc	294	58
5	gtttctactactgggtgcttg	acagaaatttggagttgccacag	250	58
6	aagacagggcacagcacagc	ccagaacacagccactctgc	384	58
7	ggctggcccatgtttatcttg	aggggtgtggcctttctgag	502	58
8	tccatcaccacactctgtcc	ctttccaccctgtccatc	339	58
9	ttagtgagccctgtggttcc	tgtcatggcgaacagcattg	255	58
10	tggctggggaattctgaattg	tcagcaaagcccatctcagg	304	58
11	ggggcttctctttgtgtctc	tgtggcctgtcctcattgac	353	58
12	gggttgggtcatctctctcc	tcctgtgacagcctctatcc	403	58
13	gccatttcccttctgacacg	gcagacagcaggtaaacacag	334	58
14	ggaaaagagaaggagcctgtgg	cggaggagtgatgagaag	386	58
15	ctgggtgggaatgtggacacc	attcatggctgcccacaagc	214	58
16	ctgggcccacattctgtc	cggctcctctctctgttc	203	58
17	tctccccctaattgggtgtg	ggatggggcagatgagaacg	207	58
18	gcgttctcatctgccattc	gggtgttaaacgcaaggatgg	246	58
19	acagcaagggaaggcagag	tgtctgtctcccaagtcag	263	58
20	cctggctgactccaggtttc	acactgggagggcatgtgag	185	58
21	agctcagcaggaggaatgg	ttcagctgcactccacagag	342	58

microsatellite marker set from Applied Biosystems (ABI Prism linkage mapping set version 2, Applied Biosystems, Foster City, California, USA) and at MRC geneservice in Cambridge with use of the GeneChip Mapping 10K 2.0 array from Affymetrix (Santa Clara, California, USA). Additional homozygosity mapping for *POMT2* was undertaken by polymerase chain reaction (PCR) of the flanking microsatellite markers D14S279, D14S983, and D14S59, which were subsequently resolved on 8% polyacrylamide sequencing gels and developed by silver staining.

Mutation analysis

All 21 exons of the *POMT2* gene were amplified using specific primers for the 5'- and 3'-flanking intron sequences. Primers and PCR conditions are given in table 1. After purification from agarose gels, the PCR products were used for direct

sequencing using the BigDye terminator kit (Perkin Elmer Applied Biosystems, Norwalk, Connecticut, USA), which were analysed on an ABI3700 capillary sequencer. The presence of the identified mutations in the normal population was tested by restriction enzyme analysis in chromosomes from control individuals. For this, the relevant amplicon was digested with *TaqI* (c.1912C→T), *HpyCH4 IV* (c.1005+1G→A), and *NciI* (c.1261delC) (New England BioLabs, Beverly, Massachusetts, USA).

Immunohistochemistry

Muscle biopsies from control and WWS patients were obtained after informed consent of patients and approval of the ethics commission. Myoblast cell cultures were established by enzymatic and mechanical treatment of muscle biopsies and by plating in Dulbecco's modified Eagle's

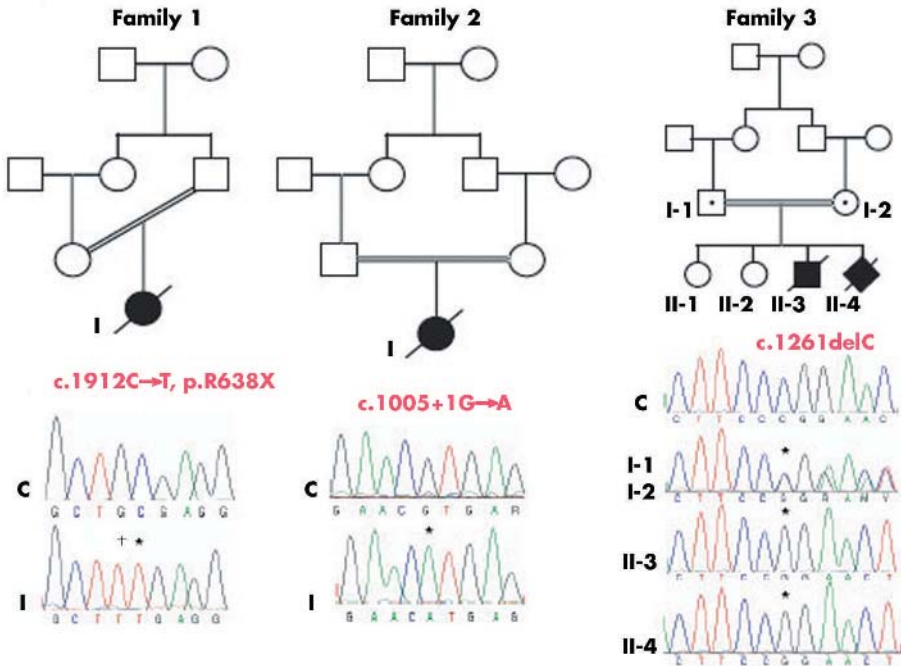

Figure 1 *POMT2* mutations in families with Walker-Warburg syndrome (WWS). For each of the families with *POMT2* mutations the pedigrees and DNA sequencing results are shown. Mutations are indicated with an asterisk (*). Patient 1 is homozygous for a nonsense mutation in exon 19 (c.1912C→T, p.R638X). The mutation in this patient is preceded by a known polymorphism indicated by a dagger (†) sign. Patient 2 is homozygous for a mutation in intron 8 (c.1005+1G→A) which is predicted³² to result in the disruption of the donor site for intron splicing of intron 8. This mutation also disrupts a restriction site for the *HpyCH4 IV* enzyme and was not present in 100 chromosomes of controls. Patient 3 is homozygous for a deletion of 1 bp in exon 12 (c.1261delC) which tends to a premature stop codon (p.T433X). The same mutation was found heterozygously in both parents and homozygously in an affected sibling in this family.

medium plus fetal calf serum (FCS), penicillin, streptomycin, and amphotericin B (Sigma, Poole, Dorset, UK).²⁵ Myotubes were obtained by confluent myoblast cultures allowed to differentiate for seven days in cultures medium. Samples for immunohistochemical analysis were fixed in 2% paraformaldehyde in phosphate buffer saline (PBS) and incubated overnight with an anti- α -dystroglycan monoclonal antibody (VIA4-1, Upstate Biotechnology, Lake Placid, New York, USA) diluted 1/50, washed with PBS and then with an anti-mouse IgG TRITC conjugated antibody (Dako, Glostrup, Denmark). The same sample was then incubated with a polyclonal anti-caveolin 3 antibody (Santa Cruz Biotechnology, Santa Cruz, California, USA) diluted 1/50 followed by FITC conjugated anti-goat antibody. The sample was washed in PBS, mounted in Pro-long anti-fade reagent (Molecular Probes, Eugene, Oregon, USA), and examined with a Nikon epifluorescence microscope at a magnification of $\times 100$.

Immunohistochemistry on muscle biopsies was carried out as described by Jimenez-Mallebrera *et al.*²⁶ In Brief, frozen 8 μ m sections were incubated with primary monoclonal antibodies to β -DG (NCL-b-DG, Novocastra Laboratories, Newcastle upon Tyne, UK), α -DG (IIH6, Upstate Biotechnology), and sheep polyclonal antibody recognising the core protein of α -DG.²⁷ These were then revealed with an appropriate biotinylated secondary antibody (Amersham 1:200; Amersham Life Sciences, Amersham, UK) followed incubation with streptavidin conjugated to Alexa 594 (Molecular Probes) and visualised by epifluorescence microscopy.

RESULTS

Direct linkage mapping of candidate genes using genome-wide homozygosity data

We carried out genome-wide homozygosity mapping of 12 WWS patients from 11 unrelated consanguineous families in which linkage to the known WWS loci (*POMT1*, *Fukutin*, and *FKRP*) has been excluded. Depending on the amount of DNA available we used the 10 cM spaced microsatellite marker set (ABI Prism linkage mapping set version 2) or the GeneChip Mapping 10K 2.0 Array (Affymetrix). As can be expected from the genetic heterogeneity of WWS, these homozygosity mapping results of mostly singletons failed to point to a single WWS locus and indeed indicated further genetic heterogeneity. Although we failed to detect *POMT2* mutations in an earlier study of 24 WWS families,²² we targeted *POMT2* as a candidate gene based on the premise that all three previously identified WWS genes—*POMT1*, *fukutin* and *FKRP*—are involved in O-mannosyl glycan synthesis. A similar function is likely for *POMT2*, based on the overlapping expression profiles and homologous amino acid composition compared with *POMT1*. In addition, recent reports indicate that *POMT2* is required for the enzymatic activity of *POMT1* in human as well as *Drosophila*.^{19–21} Our new mapping data indicated possible linkage to the *POMT2* locus in four of 11 unrelated WWS families.

Mutation analysis of *POMT2*

Mutation analysis in all four families led to the identification of mutations in two of these, a nonsense mutation (c.1912C→T, p.R638X) in patient 1 and a splice site mutation

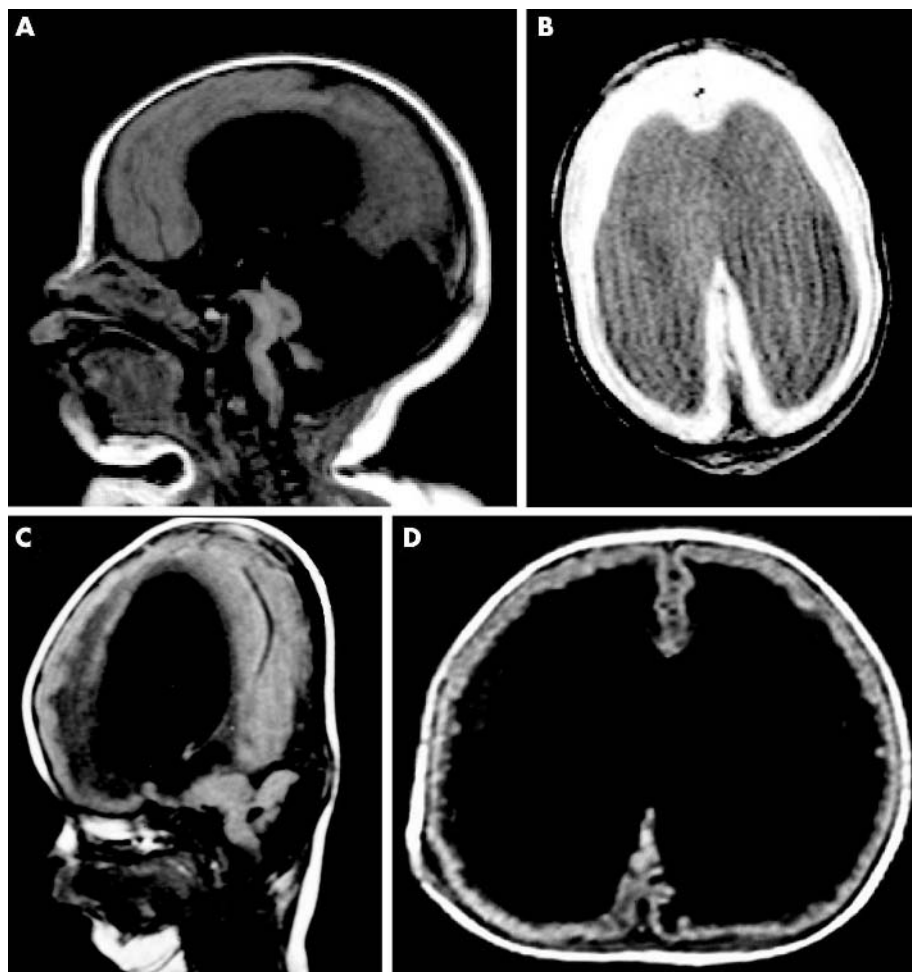

Figure 2 Brain magnetic resonance imaging of patient 1 at two days of age (A and B) and patient 2 at 16 months of age (C and D). Both patients show hydrocephalus, dilatation of the ventricles, agyria, cerebellar hypoplasia, and absence of the corpus callosum.

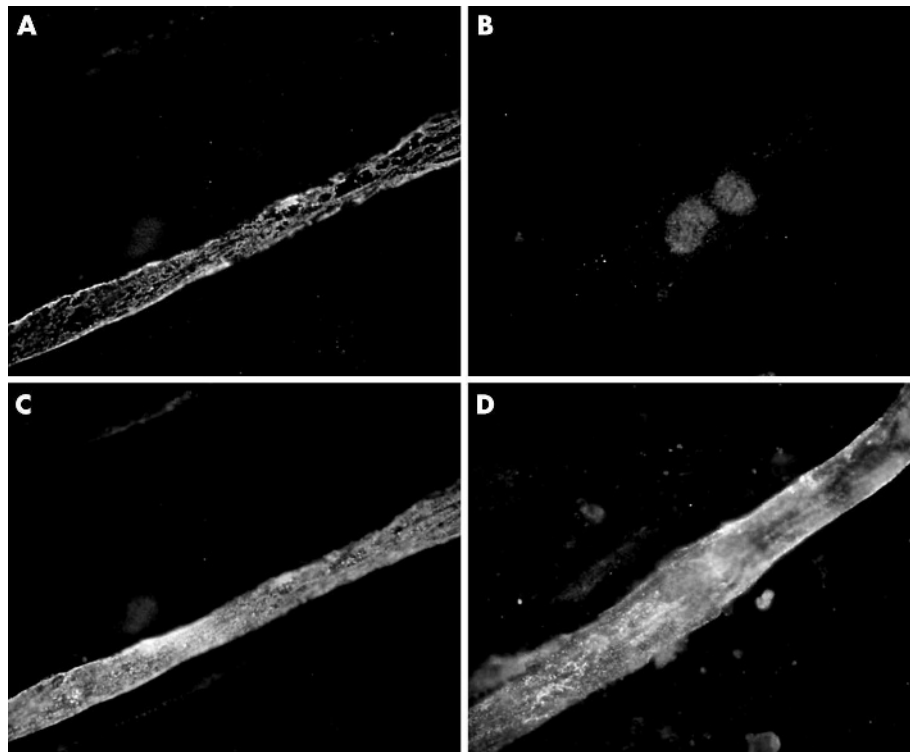

Figure 3 Immunofluorescence analysis of cultured myotubes obtained from a control individual (A and C) and patient 2 (B and D). A double labelling was carried out with anti- α -DG glycoepitope antibody (VIA4-1) (A and B), and anti-caveolin3, a marker of muscle differentiation (C and D). These were visualised using an anti-mouse TRITC conjugated secondary antibody and an anti-goat FITC conjugated antibody, respectively. In control myotube, α -DG labelling co-localises with caveolin3 at the sarcolemma. In the WWS patient myotube, caveolin 3 was expressed with a pattern similar to the control myotube while α -DG staining was severely reduced. Magnification $\times 500$. α -DG, α -dystroglycan; WWS, Walker-Warburg syndrome.

(c.1005+1G→A) in patient 2, both found in homozygosity. Both mutations result in the disruption of a restriction site for *Taq1* and *HpyCH4 IV*, in exon 19 and exon 8, respectively. These disruptions were not observed in control individuals digested with *Taq1* (170 chromosomes) and *HpyCH4 IV* (290 chromosomes). No mutations were detected in the *POMT2* exons in the other two families that showed linkage to the *POMT2* locus. Reasons for this could be that their linkage was a fortuitous finding or that a mutation resides in parts of the *POMT2* gene such as an intron or regulatory elements that have not been analysed. An additional six consanguineous WWS families were then tested for homozygosity at the *POMT2* locus. In two of these WWS families the data were consistent with linkage to *POMT2*. We identified a homozygous 1 base pair (bp) deletion (c.1261delC) in one of these families. This mutation introduces a premature stop codon (p.T433X). The mutation was also homozygously present in an affected sibling and disrupts one of the two restriction sites for *NciI* in exon 12, which was used to verify the absence of this mutation in 140 control chromosomes from the normal population. Pedigrees and DNA sequencing results of the three *POMT2* mutated families are shown in fig 1.

Clinical description WWS patients with *POMT2* mutations

Patient 1 is a girl born to uncle-niece consanguineous Moroccan parents. A prenatal ultrasound indicated hydrocephalus which was confirmed by magnetic resonance imaging, which also showed type II lissencephaly (fig 2, panels A and B). At birth at 37 weeks gestation, weight was 3150 grams, and head circumference 36 cm. The child was severely hypotonic. Ophthalmological examination showed bilateral Peters anomaly with cataracts, left sided microphthalmia, and right sided buphthalmos. The creatine kinase was greatly raised at 12 144 U/l. MRI of the brain documented hydrocephalus, cobblestone lissencephaly, and aplasia of the corpus callosum.

Patient 2 is a male child born to first cousin Pakistani parents. Severe hydrocephalus was diagnosed prenatally on ultrasound and the child was delivered by caesarean section. A left sided cleft lip and palate was diagnosed. Imaging of the brain by MRI revealed aplasia of the posterior vermis, hypoplasia of the pons and cerebellum, and severe hydrocephalus and cobblestone cortex (fig 2, panels C and D). Ophthalmological investigation documented bilateral cataracts and persistent pupillary membrane. The retina could not be visualised. A muscle biopsy was consistent with a diagnosis of congenital muscular dystrophy. There was increased variability of fibre diameter, increased endomysial fibrosis, and basophilic regeneration. External genitalia were normal. The child died at the age of six months.

Patient 3 is a male infant referred at the age of two months and one week because of severe neonatal hypotonia, developmental delay, and poor visual behaviour, as previously reported.²⁶ He was the third child of a consanguineous Bengali family. His older siblings were healthy. Congenital hydrocephalus required a shunt at two weeks of age. Serum creatine kinase was markedly raised. Ophthalmological examination showed bilateral lamellar cataracts, and buphthalmos caused by anterior chamber anomalies. He had no head control and no apparent response to visuoa-coustical stimuli. Brain MRI at the age of five weeks showed severe hydrocephalus with a thin and smooth cortical mantle. The patient died at eight months of age during a respiratory infection.

A further sibling was diagnosed prenatally with severe hydrocephalus at 18 weeks' gestation. This pregnancy was subsequently terminated.

Histopathology of WWS muscle tissue

Immunolabelling of the glycoepitope of α -DG with the VIA4-1 antibody²⁸ in cultured myotubes from patient 2 showed severely reduced staining compared with control myotubes (fig 3, panels A and B). Control labelling with anti-caveolin3, a marker of muscle differentiation, showed that α -DG

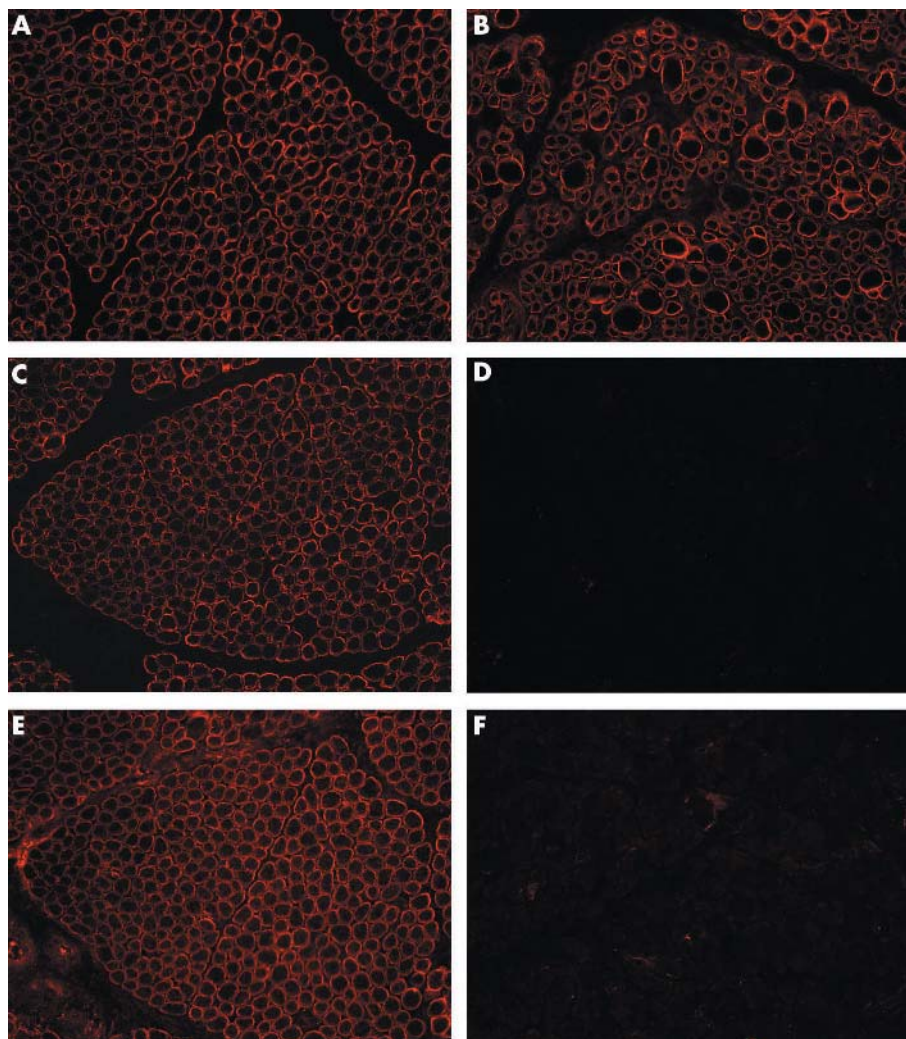

Figure 4 Muscle biopsy of control muscle (A, C, and E) and patient 3 (B, D, and F). Immunostaining with antibodies to β -dystroglycan (β -DG) was normal in both patient and control muscle (A and B). Immunostaining with antibodies that recognise core α -dystroglycan (α -DG) (C and D) and a glycosylated epitope (IIH6) of dystroglycan (E and F) showed normal expression in control but marked reduction of staining in the patient.

co-localises with caveolin3 at the sarcolemma of myotubes derived from a control individual (fig 3C). Similar normal staining was observed in myotubes derived from patient 2 (fig 3D). Reduced staining of α -DG was also observed in patient 3 by immunolabelling of the core and glyco-epitope of α -DG (fig 4, panels D and F). Normal staining was observed for α -DG in control muscle (fig 4, panels C and E). β -DG staining was normal in the patient as well as in the control (fig 4, panels A and B). Reduction of immunolabelling of α -DG and a mild reduction of laminin- α 2 in muscle tissue from patient 3 were described previously by Jimenez-Mallebrera *et al.*²⁶ No muscle tissue was available for patient 1.

DISCUSSION

We have detected three homozygous mutations in *POMT2* in three families with typical WWS. The mutations included a nonsense mutation resulting in a premature stop codon, a splice site mutation, and a 1 bp deletion leading to a premature stop codon. All mutations were homozygous in the patients (fig 1). The phenotype seen in these WWS patients is indistinguishable from that of patients with *POMT1*, *FCMD*, or *FKRP* mutations. One of the sibpair from family 3 who carries a homozygous 1 bp deletion mutation was described earlier, and hypoglycosylation of α -DG (fig 4) and a possible reduction of laminin- α 2 in muscle tissue was documented.²⁶ Absence of glycosylated α -DG was also seen in a muscle biopsy from patient 2 in the present study (fig 3).

This is consistent with the postulated role of O-glycosylation in normal neuromuscular, brain, and eye development.^{11 29}

Although previously no enzymatic activity of *POMT1* and *POMT2* was determined in vertebrates, the involvement of *POMT1* in WWS, the high amino acid identity between the two paralogues, and the overlapping expression pattern was reason to hypothesise that mutations in *POMT2* also give rise to WWS.³⁰ For this reason we previously undertook mutation analysis of *POMT2* in 24 unrelated patients but no causative mutations were detected.²² In this study, 17 additional families were investigated, of which six showed possible linkage to the *POMT2* locus. We found *POMT2* mutations in three of these (fig 1), resulting in a frequency of 7% (3 of 41 families). Thus the incidence of *POMT2* mutations appears to be in the same range as that of *POMT1*. *POMT1* mutations were previously detected at a frequency of 20% and 7% in two large samples of WWS patients.^{22 31} This is in accordance with the requirement of both proteins to obtain O-mannosyl-transferase activity.^{19 21} So far, mutations in *POMT1*, *POMT2*, *fukutin*, and *FKRP* together explain almost one third of the WWS patients in our cohort. The majority of WWS cases remain unexplained and further genetic heterogeneity is likely from our genome-wide homozygosity data.

ACKNOWLEDGEMENTS

We thank the families for contributing material for this study, MRC Geneservice Cambridge and our linkage facility for the genome-wide homozygosity mapping, and C Jimenez-Mallebrera for help with

immunohistochemical analysis. This work was supported by grants from the "Prinses Beatrix Fonds" (MAR02-117), the Dutch foundation for Scientific Research (NWO, 903-42-190), "Hersenstichting Nederland" (11F503.21), the Netherlands Genomics Initiative (Horizon programme), Fondazione Carisbo, Italy, Stichting Spieren voor Spieren, and also the Muscular Dystrophy Campaign grant to FM is gratefully acknowledged.

Authors' affiliations

J van Reeuwijk, M Janssen, C van den Elzen, D B-V de Bernabé*, H Scheffer, H G Brunner, H van Bokhoven, Department of Human Genetics, Radboud University Nijmegen Medical Centre, Nijmegen, Netherlands

M A Huynen, CMBI (Centre for Molecular and Biomolecular Informatics), NCLMS (Nijmegen Centre for Molecular Life Sciences), Radboud University Nijmegen Medical Centre

A Verrips, Department of Neurology, Canisius Wilhelmina Hospital, Nijmegen

P Sabatelli, ITOI (Istituto per i Trapianti d'Organo e l'Immunocitologia), Consiglio Nazionale delle Ricerche, c/o Istituto Ortopedico Rizzoli, Bologna, Italy

L Merlini, Neuromuscular Unit, Istituto Ortopedico Rizzoli

M Boon, Department of Neurology, University Medical Centre Groningen, Groningen, Netherlands

M Brockington, F Muntoni, Dubowitz Neuromuscular Centre, Imperial College, Hammersmith Campus, London, UK

C A Walsh, Howard Hughes Medical Institute and Department of Neurology, Beth Israel Deaconess Medical Center, Boston, Massachusetts, USA

P G Barth, Department of Paediatric Neurology, Academic Medical Centre, Emma Childrens' Hospital AMC, University of Amsterdam, Amsterdam, Netherlands

*Present address: Howard Hughes Medical Institute, Department of Physiology and Biophysics, University of Iowa, Iowa City, Iowa, USA

Competing interests: none declared

REFERENCES

- Dobyns WB**, Pagon RA, Armstrong D, Curry CJ, Greenberg F, Grix A, Holmes LB, Laxova R, Michels VV, Robinow M. Diagnostic criteria for Walker-Warburg syndrome. *Am J Med Genet* 1989;**32**:195-210.
- Cormand B**, Pihko H, Bayes M, Valanne L, Santavuori P, Talim B, Gershoni-Baruch R, Ahmad A, van Bokhoven H, Brunner HG, Voit T, Topaloglu H, Dobyns WB, Lehesjoki AE. Clinical and genetic distinction between Walker-Warburg syndrome and muscle-eye-brain disease. *Neurology* 2001;**56**:1059-69.
- van Reeuwijk J**, Brunner HG, van Bokhoven H. Glyc-O-genetics of Walker-Warburg syndrome. *Clin Genet* 2005;**67**:281-9.
- Martin-Rendon E**, Blake DJ. Protein glycosylation in disease: new insights into the congenital muscular dystrophies. *Trends Pharmacol Sci* 2003;**24**:178-83.
- Martin PT**, Freeze HH. Glycobiology of neuromuscular disorders. *Glycobiology* 2003;**13**:67-75R.
- Grewal PK**, Hewitt JE. Glycosylation defects: a new mechanism for muscular dystrophy? *Hum Mol Genet* 2003;**12**(Spec No 2):R259-64.
- Muntoni F**, Brockington M, Torelli S, Brown SC. Defective glycosylation in congenital muscular dystrophies. *Curr Opin Neurol* 2004;**17**:205-9.
- Endo T**, Toda T. Glycosylation in congenital muscular dystrophies. *Biol Pharm Bull* 2003;**26**:1641-7.
- Dalkilic I**, Kunkel LM. Muscular dystrophies: genes to pathogenesis. *Curr Opin Genet Dev* 2003;**13**:231-8.
- Schachter H**, Vajsar J, Zhang W. The role of defective glycosylation in congenital muscular dystrophy. *Glycoconj J* 2004;**20**:291-300.
- Michele DE**, Barresi R, Kanagawa M, Saito F, Cohn RD, Satz JS, Dollar J, Nishino I, Kelley RI, Somer H, Straub V, Mathews KD, Moore SA, Campbell KP. Post-translational disruption of dystroglycan-ligand interactions in congenital muscular dystrophies. *Nature* 2002;**418**:417-22.

- Martin PT**. Dystroglycan glycosylation and its role in matrix binding in skeletal muscle. *Glycobiology* 2003;**13**:55-66.
- Kim DS**, Hayashi YK, Matsumoto H, Ogawa M, Naguchi S, Murakami N, Sakuta R, Mochizuki M, Michele DE, Campbell KP, Nonaka I, Nishino I. POMT1 mutation results in defective glycosylation and loss of laminin-binding activity in alpha-DG. *Neurology* 2004;**62**:1009-11.
- Kanagawa M**, Saito F, Kunz S, Yoshida-Moriguchi T, Barresi R, Kobayashi YM, Muschler J, Dumanski JP, Michele DE, Oldstone MB, Campbell KP. Molecular recognition by LARGE is essential for expression of functional dystroglycan. *Cell* 2004;**117**:953-64.
- Michele DE**, Campbell KP. Dystrophin-glycoprotein complex: post-translational processing and dystroglycan function. *J Biol Chem* 2003;**278**:15457-60.
- Willer T**, Valero MC, Tanner W, Cruces J, Strahl S. O-mannosyl glycans: from yeast to novel associations with human disease. *Curr Opin Struct Biol* 2003;**13**:621-30.
- Endo T**. O-mannosyl glycans in mammals. *Biochim Biophys Acta* 1999;**1473**:237-46.
- Gentzsch M**, Tanner W. The PMT gene family: protein O-glycosylation in *Saccharomyces cerevisiae* is vital. *EMBO J* 1996;**15**:5752-9.
- Ichimiya T**, Many H, Ohmae Y, Yoshida H, Takahashi K, Ueda R, Endo T, Nishihara S. The twisted-abdomen phenotype of drosophila POMT1 and POMT2 mutants coincides with their heterophilic protein O-mannosyltransferase activity. *J Biol Chem* 2004;**279**:42638-47.
- Martin-Blanco E**, Garcia-Bellido A. Mutations in the rotated abdomen locus affect muscle development and reveal an intrinsic asymmetry in *Drosophila*. *Proc Natl Acad Sci USA* 1996;**93**:6048-52.
- Many H**, Chiba A, Yoshida A, Wang X, Chiba Y, Jigami Y, Margolis RU, Endo T. Demonstration of mammalian protein O-mannosyltransferase activity: coexpression of POMT1 and POMT2 required for enzymatic activity. *Proc Natl Acad Sci USA* 2004;**101**:500-5.
- Beltran-Valero de Bernabe D**, Currier S, Steinbrecher A, Celli J, van Beusekom E, van der Zwaag B, Kayserili H, Merlini L, Chitayat D, Dobyns WB, Cormand B, Lehesjoki AE, Cruces J, Voit T, Walsh CA, van Bokhoven H, Brunner HG. Mutations in the O-mannosyltransferase gene POMT1 give rise to the severe neuronal migration disorder Walker-Warburg syndrome. *Am J Hum Genet* 2002;**71**:1033-43.
- de Bernabe DB**, van Bokhoven H, van Beusekom E, Van den Akker W, Kant S, Dobyns WB, Cormand B, Currier S, Hamel B, Talim B, Topaloglu H, Brunner HG. A homozygous nonsense mutation in the fukutin gene causes a Walker-Warburg syndrome phenotype. *J Med Genet* 2003;**40**:845-8.
- Beltran-Valero de Bernabe D**, Voit T, Longman C, Steinbrecher A, Straub V, Yuva Y, Herrmann R, Sperner J, Korenke C, Dienes C, Dobyns WB, Brunner HG, van Bokhoven H, Brockington M, Muntoni F. Mutations in the FKRP gene can cause muscle-eye-brain disease and Walker-Warburg syndrome. *J Med Genet* 2004;**41**:e61.
- Cenni V**, Sabatelli P, Mattioli E, Marmiroli S, Capanni C, Ognibene A, Squarzoni S, Maraldi NM, Bonne G, Columbaro M, Merlini L, Lattanzi G. Lamin A N-terminal phosphorylation is associated with myoblast activation: impairment in Emery-Dreifuss muscular dystrophy. *J Med Genet* 2005;**42**:214-20.
- Jimenez-Mallebrera C**, Torelli S, Brown SC, Feng L, Brockington M, Sewry CA, Beltran-Valero dB, Muntoni F. Profound skeletal muscle depletion of alpha-dystroglycan in Walker-Warburg syndrome. *Eur J Paediatr Neurol* 2003;**7**:129-37.
- Herrmann R**, Straub V, Blank M, Kutzick C, Franke N, Jacob EN, Lenard HG, Kruger S, Voit T. Dissociation of the dystroglycan complex in caveolin-3-deficient limb girdle muscular dystrophy. *Hum Mol Genet* 2000;**9**:2335-40.
- Ervasti JM**, Campbell KP. Membrane organization of the dystrophin-glycoprotein complex. *Cell* 1991;**66**:1121-31.
- Moore SA**, Saito F, Chen J, Michele DE, Henry MD, Messing A, Cohn RD, Ross-Barta SE, Westra S, Williamson RA, Hoshi T, Campbell KP. Deletion of brain dystroglycan recapitulates aspects of congenital muscular dystrophy. *Nature* 2002;**418**:422-5.
- Willer T**, Amselgruber W, Deutzmann R, Strahl S. Characterization of POMT2, a novel member of the PMT protein O-mannosyltransferase family specifically localized to the acrosome of mammalian spermatids. *Glycobiology* 2002;**12**:771-83.
- Currier SC**, Lee CK, Chang BS, Bodell AL, Pai GS, Job L, Lagae LG, Al Gazali IJ, Eyaid WM, Enns G, Dobyns WB, Walsh CA. Mutations in POMT1 are found in a minority of patients with Walker-Warburg syndrome. *Am J Med Genet A* 2005;**133A**:53-7.
- Reese MG**, Eckman FH, Kulp D, Haussler D. Improved splice site detection in Genie. *J Comput Biol* 1997;**4**:311-23.