

# VU Research Portal

## Clinical assessment of the development of hypertrophic cardiomyopathy by cardiovascular magnetic resonance imaging

Brouwer, W.P.

2014

### **document version**

Publisher's PDF, also known as Version of record

[Link to publication in VU Research Portal](#)

### **citation for published version (APA)**

Brouwer, W. P. (2014). *Clinical assessment of the development of hypertrophic cardiomyopathy by cardiovascular magnetic resonance imaging*. [PhD-Thesis - Research and graduation internal, Vrije Universiteit Amsterdam].

### **General rights**

Copyright and moral rights for the publications made accessible in the public portal are retained by the authors and/or other copyright owners and it is a condition of accessing publications that users recognise and abide by the legal requirements associated with these rights.

- Users may download and print one copy of any publication from the public portal for the purpose of private study or research.
- You may not further distribute the material or use it for any profit-making activity or commercial gain
- You may freely distribute the URL identifying the publication in the public portal ?

### **Take down policy**

If you believe that this document breaches copyright please contact us providing details, and we will remove access to the work immediately and investigate your claim.

### **E-mail address:**

[vuresearchportal.ub@vu.nl](mailto:vuresearchportal.ub@vu.nl)

# ***III***

## Increased left ventricular torsion in hypertrophic cardiomyopathy mutation carriers with normal wall thickness

Wessel P. Brouwer\*, Iris K. Rüssel\*, Tjeerd Germans, Paul Knaapen, J. Tim  
Marcus, Jolanda van der Velden, Marco J.W. Götte, Albert C. van Rossum

*J Cardiovasc Magn Reson. 2011;13:3.*

\*Both authors contributed equally

## **Abstract**

### ***Background***

Increased left ventricular (LV) torsion has been observed in patients with manifest familial hypertrophic cardiomyopathy (HCM), and is thought to be caused by subendocardial dysfunction. We hypothesize that increased LV torsion is already present in healthy mutation carriers with normal wall thickness.

### ***Methods***

Seventeen carriers with an LV wall thickness <10 mm, and seventeen age and gender matched controls underwent CMR cine imaging and tissue tagging. LV volumes and mass were calculated from the cine images. LV torsion, torsion rate, endocardial circumferential strain and torsion-to-endocardial-circumferential-shortening (TECS) ratio, which reflects the transmural distribution in contractile function, were determined using tissue tagging.

### ***Results***

LV volumes, mass and circumferential strain were comparable between groups, whereas LV ejection fraction, torsion and TECS-ratio were increased in carriers compared to controls ( $63\pm3\%$  vs.  $60\pm3\%$ ,  $p=0.04$ ,  $10.1\pm2.5^\circ$  vs.  $7.7\pm1.2^\circ$ ,  $p=0.001$ , and  $0.52\pm0.14^\circ/\%$  vs.  $0.42\pm0.10^\circ/\%$ ,  $p=0.02$ , respectively).

### ***Conclusions***

Carriers with normal wall thickness display increased LV torsion and TECS-ratio with respect to controls, which might be due to subendocardial myocardial dysfunction. As similar abnormalities are observed in patients with manifest HCM, the changes in healthy carriers may be target for clinical intervention to delay or prevent the onset of hypertrophy.

## Introduction

Hypertrophic cardiomyopathy (HCM) is characterized by asymmetrical (septal) hypertrophy in the absence of increased external load and is caused by mutations in mainly sarcomeric genes that have an autosomal-dominant pattern of inheritance [1,2]. Several echocardiographic and magnetic resonance studies demonstrated abnormal left ventricular (LV) systolic and diastolic function in patients with manifest HCM [3-5]. As the genetic defect is present from birth, family members of patients with manifest HCM are at risk to develop HCM. However, at present, little is known about changes in cardiac function which precede cardiac hypertrophy. Identification of abnormalities in cardiac function before the onset of hypertrophy may provide a basis for clinical intervention to delay or prevent the progression to manifest HCM in mutation carriers.

In the healthy heart, myocardial deformation is predominantly based on contraction of helically oriented bundles of myofibers in the endo- and epicardium [6]. A parameter which directly relates to the functional status of these bundles of myofibers is LV torsion [7]. Torsion is described as the overall twisting or 'wringing' motion of the heart caused by an opposite rotation of the base and apex. Torsional deformation is important during LV contraction, since it distributes strain homogeneously over the LV wall [8]. In the absence of torsion, subendocardial fibers would shorten to a greater extent than subepicardial fibers, leading to non-uniform transmural fiber shortening. Mathematical models [8] have shown that a well balanced interplay between torsion and ejection volume is necessary to diminish differences between subendo- and subepicardial contraction. Since LV ejection is directly dependent on subendocardial circumferential strain, the constant ratios of torsion to subendocardial circumferential strain (so called torsion-to-shortening



ratio (TSR) [9]), detected in humans and animals with structural normal hearts, confirm the interplay between LV ejection and torsion in vivo [9,10].

Altered torsion is found to be a sensitive marker for both systolic and diastolic dysfunction [11-18]. Elevated torsion and/or TSR-ratios have been detected almost exclusively in patients with LV hypertrophy caused by increased hemodynamic loading conditions (i.e. aortic valve stenosis [11,17] or hypertension [19]), and in HCM patients [20]. However, elderly with normal LV wall dimensions also show increased left ventricular torsion, indicating that age-related myocardial alterations contribute to changes in the pattern of contraction in this population [12]. Histological studies [21-25] revealed a variety of structural myocardial abnormalities in manifest HCM (i.e. myocardial disarray, thickening of the intima layer of small subendocardial arterioles and areas of fibrosis). As myocardial architecture might already be altered in pre-hypertrophied mutation carriers, we hypothesize that torsion is altered in HCM mutation carriers with normal wall thickness. In the present study LV torsion was evaluated in mutation carriers and an age and gender matched control population using cardiac magnetic resonance imaging (CMR).

## **Methods**

### ***Subjects***

Seventeen HCM mutation carriers and seventeen age and gender matched controls without medical history (e.g. no evidence of other systemic or cardiac disease associated with LV hypertrophy) were included in the study. Families of control patients were deprived of sudden cardiac death and cardiomyopathies. Carriers were first-degree relatives of HCM index patients and recruited after genetic testing

at the cardiogenetic outpatients' clinic. They had either a 2373insG mutation in the gene encoding for cardiac myosin binding protein C (MYBPC3) [26], or a Glu62Gln missense mutation in the gene encoding for alpha-tropomyosin (TPM1) [27], as described previously [28]. All carriers had a LV wall-thickness <10 mm and showed no signs of LV outflow tract obstruction, as measured by routine echocardiography within one year prior to inclusion. In all participants, a standard physical examination was executed directly before CMR acquisition. The study was approved by the institutional medical ethics committee and conducted according to the declaration of Helsinki. Written informed consent was obtained from all participants before entering the study.

### ***Cardiac magnetic resonance imaging***

All subjects were imaged on a 1.5 T whole body scanner (Magnetom Sonata, Siemens, Erlangen, Germany), using a six-channel phased-array body coil. All cine studies were performed in a single breath hold during mild expiration. Retro-triggered, balanced steady-state free precession (SSFP) short-axis cine imaging with full coverage of the LV was acquired for quantification of LV volumes, mass and ejection fraction (EF) (Figure 1). Image parameters were: slice thickness 5 mm, slice gap 5 mm, temporal resolution <50 ms, 20 phases per cardiac cycle, echo time 1.54 ms, repetition time 3.2 ms, flip angle 60 degrees and a typical image resolution of 1.3\*1.6 mm. For analysis of left atrial (LA) volume, the same acquisition was performed in a transversal orientation, planned on an end-diastolic 2-chamber view at the level of the lower leading edge of the mitral valve annulus as described previously [29]. The LA was subsequently fully covered by a stack of transversely oriented slices. A high temporal resolution (14 ms) 3-chamber cine image was performed to determine the

opening and closing time of the valves. In addition, in 15 of the control subjects and in 13 of the HCM mutation carriers, velocity encoded cine MRI was applied for quantification of mitral valve inflow velocities in order to obtain E/A ratios as reflection of diastolic function. Flow measurements were performed in a retrospective fast low angle shot (FLASH) phase-contrast technique with a velocity sensitivity set at  $100 \text{ cm}\cdot\text{s}^{-1}$  [30]. Myocardial tissue tagging (Figure 1) was performed at three short-axis slices, located at  $\frac{1}{4}$  (base),  $\frac{1}{2}$  (mid), and  $\frac{3}{4}$  (apex) of the length between the mitral valve and the apex, planned on an end-systolic four-chamber image. Sinusoidal, complementary tagged (CSPAMM) images were acquired with a retro-triggered SSFP sequence using a multiple brief expiration breath hold scheme [31]. Temporal resolution was 15 ms. The imaging parameters were as follows: field of view:  $300 \times 300 \text{ mm}^2$ , flip-angle:  $20^\circ$ , repetition time: 3.6 ms, echo time: 1.8 ms, receiver bandwidth: 850 Hz/pixel, matrix size:  $256 \times 78$ , slice thickness: 6 mm, tag-line distance: 7 mm. Acquisition time per slice was approximately 3-4 minutes.

### ***Post-processing***

LV and LA volumes, mass and blood-flow velocities were analyzed offline, using dedicated software packages (Mass and Flow, Medis, Leiden, the Netherlands). From these, volumes, ejection fraction (EF), stroke volume (SV) and E/A ratio were derived. From the tagging images, LV torsion was calculated as the circumferential-longitudinal shear angle using Harmonic Phase displacement tracking as described before [32,33]. For this, endo- and epicardial contours were drawn on the harmonic magnitude (HARM) images (Figure 1) [34]. Since this method includes the radius and the length of the ventricle, torsional values are comparable between hearts of different sizes. Torsion was calculated between the basal and apical slices, between

the basal and mid slices and between the mid and apical slices. From the torsion curves, peak torsion was derived. Peak rate of systolic and diastolic torsion was determined by calculating the time derivative of the torsion curves, with a temporal resolution of three phases (45 ms). The peak rates of systolic and diastolic torsion were corrected for peak torsion, since this parameter has been shown to increase in proportion to the value of peak torsion during exercise [35]. Furthermore, Lagrangian circumferential strain was calculated from the tagging images using the Harmonic Phase method as described previously [36]. Strains were assessed for the inner (subendocardial) layer of the myocardium, encompassing 50% of the LV wall. Therefore, the epicardial contour (green line in Figure 1) was automatically shifted towards the centre of the wall. Peak values were determined from the strain curves. Besides, the ratio of peak LV torsion to peak endocardial circumferential shortening (TECS-ratio) was calculated as an alternative to TSR. We must note that TECS and TSR are not comparable in absolute terms, since the calculation of subendocardial circumferential strain is based upon different definitions (TSR see [10-12,17] ).





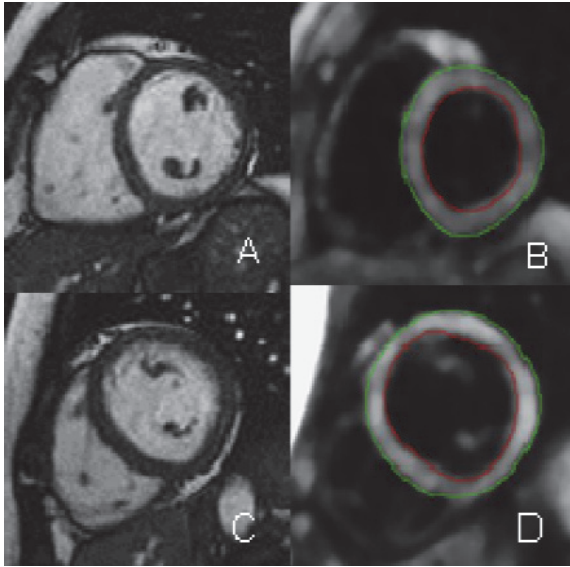

Figure 1. CMR imaging techniques used for morphological and functional assessment. A: End-diastolic basal short-axis SSFP image of a healthy control, used for quantification of LV volumes and mass. B: LV basal short-axis end-diastolic HARM-image of the same patient as (A) with manually drawn epicardial (green) and endocardial (red) contours. By using Harmonic phase (HARP) analysis, myocardial deformation can be monitored throughout the cardiac cycle, allowing determination of left ventricular torsion and subendocardial circumferential strain (inner 50% of the LV wall) throughout the cardiac cycle. C: End-diastolic short axis SSFP image of a HCM mutation carrier, showing normal cardiac morphology and dimensions. D: LV short axis HARM-image of the same carrier as (C) acquired at end-systole.

### ***Statistical analysis***

All data are presented as mean  $\pm$  SD. LA and LV volumes, LV mass, function, torsion, torsion rates and circumferential strain were compared between the carrier and the control group using Student's T-test or Mann-Whitney U test, when appropriate. Torsion was calculated on different longitudinal levels (base-mid, mid-apex) and compared within patients using paired Student's T-test. Interobserver variability in peak LV torsion was assessed by redrawing of myocardial contours in 5 randomly selected healthy subjects and carriers and recalculating peak torsion by two independent observers. Bland-Altman analysis and intraclass correlation (ICC) were

assessed to determine agreement. Two-sided p-values < 0.05 were considered as statistically significant.

## Results

Subject characteristics are presented in Table 1. No differences in baseline characteristics were observed between the carriers and the control group. In total, mutation carriers from 10 different families were included. The majority of carriers (13/17) had a MYBPC3 mutation, and four had a mutation in the TPM1 gene.

**Table 1.** Baseline characteristics.

	Carriers (n=17)	Controls (n=17)	p-value
Age (years)	40±12	38±13	n.s.
Gender (male/female)	5/12	8/9	n.s.
Systolic blood pressure (mmHg)	115±12	118±7	n.s.
Diastolic blood pressure (mmHg)	66±9	69±7	n.s.
Heart rate (bpm)	63±9	68±8	n.s.
Body surface area (m <sup>2</sup> )	1.90±0.19	1.90±0.21	n.s.

n.s.= non-significant; bpm=beats per minute.

In Table 2, volumes and function analysis can be found. The EF was slightly but significantly higher in carriers (p=0.04). The LV mass and volumes were similar in both groups. Furthermore, indices of diastolic function (E/A ratio, LA volumes and

isovolumetric relaxation time (IVRT)) showed no significant differences between carriers and controls.

**Table 2.** LV and LA volumes and function.

	Carriers (n=17)	Controls (n=17)	p-value
LV mass (g)	104±26	104±30	n.s.
LV mass/EDV ratio (g/ml)	0.59±0.13	0.57±0.08	n.s.
LV mass/BSA (g/m <sup>2</sup> )	54.6±11.4	54.4±11.4	n.s.
LVEDV (ml)	177±29	180±35	n.s.
LVESV (ml)	67±12	72±16	n.s.
LV Stroke volume (ml)	111±19	108±20	n.s.
LV Ejection fraction (%)	63±3	60±3	0.04
LAEDV (ml)	49±16	40±9	n.s.
LAESV (ml)	111±30	101±20	n.s.
IVRT (ms)	96±14	92±18	n.s.
E/A ratio	1.62±0.70	1.64±0.61	n.s.

\*EDV: end-diastolic volume, ESV: end-systolic volume. Isovolumetric relaxation time (IVRT); results are mean±SD; n.s. = non significant

A significant increase in peak base-apex torsion was found in HCM mutation carriers with respect to controls (p=0.001) (Table 3, Figure 2), while peak circumferential strain was similar. Hence, TECS-ratio was significantly increased in the carrier group (Figure 2). No significant differences could be detected in peak systolic and diastolic torsion rate, after correction for peak torsion. This is also shown in Figure 3, which visually outlines that increased torsion is accompanied with a similar increment of (uncorrected) torsion rates. There was no significant difference between torsion measured at different levels (base-mid, mid-apex) of the LV (data not shown). Inter-

observer agreement for peak torsion was high, with an ICC of 0.94 (95% confidence interval: 0.79-0.99), and limits of agreement are  $-0.1 \pm 16.4\%$  (Figure 4). It should be noted that inter-observer agreement is only dependent on drawing of contours, as further calculation of torsion and its peak value is observer-independent.

**Table 3.** Torsion analysis.

	Carriers (n=17)	Controls (n=17)	p-value
Peak torsion ( $^{\circ}$ )	10.1 $\pm$ 2.5	7.7 $\pm$ 1.2	0.001
Peak systolic torsion rate ( $^{\circ}$ /s)	53 $\pm$ 15	39 $\pm$ 5	0.001
Peak diastolic torsion rate ( $^{\circ}$ /s)	-71 $\pm$ 17	-54 $\pm$ 13	0.003
Peak systolic torsion rate / Peak torsion ( $s^{-1}$ )	5.2 $\pm$ 1.2	5.2 $\pm$ 8.9	n.s.
Peak diastolic torsion rate / Peak torsion ( $s^{-1}$ )	-7.2 $\pm$ 1.7	-7.2 $\pm$ 1.8	n.s.
Peak endocardial circumferential strain (%)	19.9 $\pm$ 2.8	18.9 $\pm$ 2.6	n.s.
TECS-ratio ( $^{\circ}$ /%)	0.52 $\pm$ 0.14	0.42 $\pm$ 0.10	0.02

Results are mean $\pm$ SD; n.s. = non significant



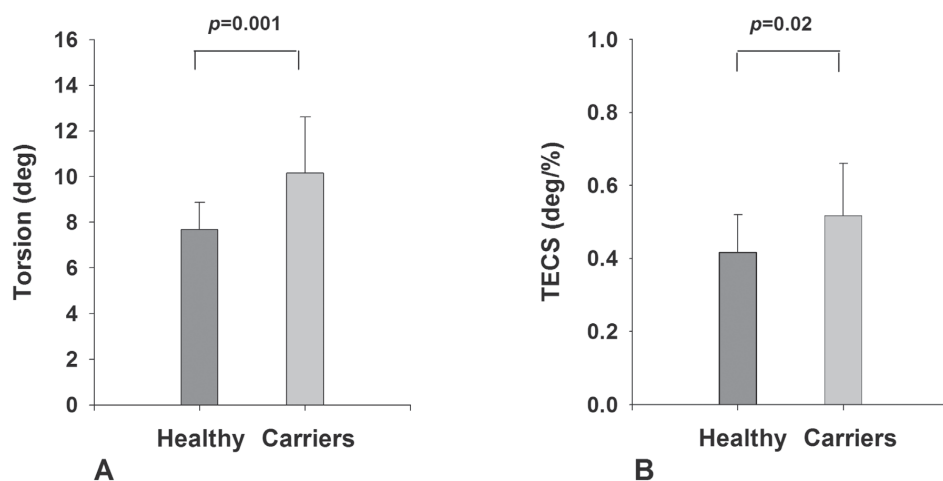

Figure 2. Error bar plots of Peak LV Torsion (A) and TECS-ratio (B) (torsion to endocardial circumferential shortening) in the control and carrier group. The difference between both groups is significant.

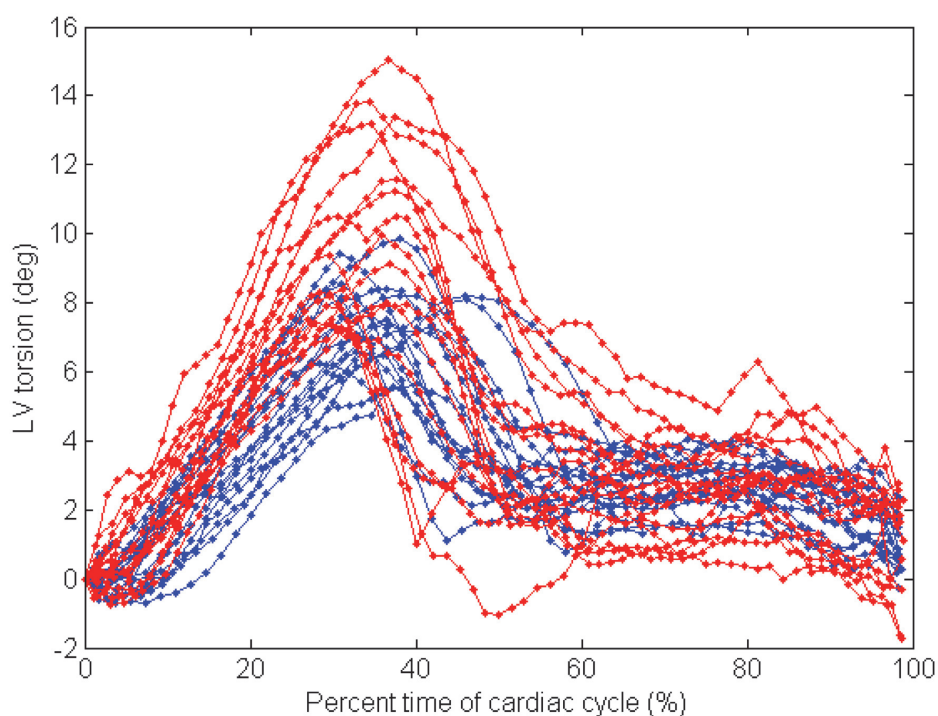

Figure 3. Individual, interpolated LV torsion curves for carriers (blue) and controls (red). Individual curves were interpolated to 100 points over their cardiac cycle.

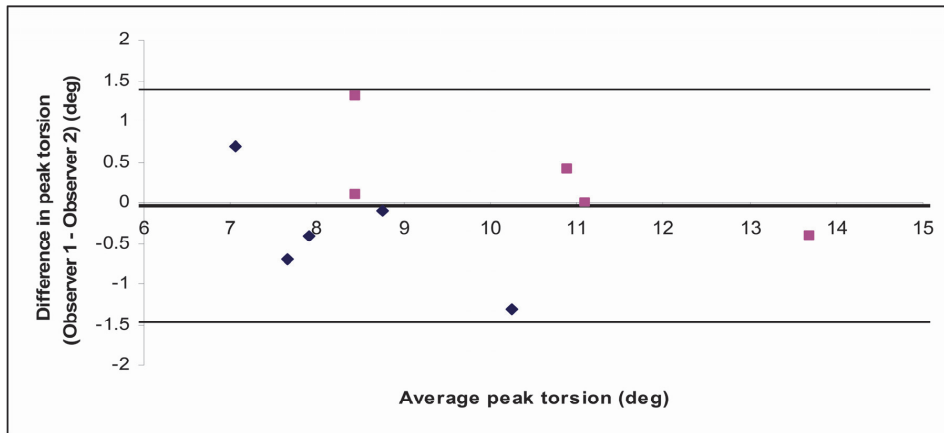

Figure 4. Bland Altman plot of peak torsion values as analyzed by two independent observers. Agreement is similar in healthy subjects (blue lozenges) and carriers (magenta squares).

## Discussion

Our study demonstrates that HCM mutation carriers have increased LV torsion in the absence of left ventricular hypertrophy. Most studies evaluating LV rotation and/or torsion were performed in patients with underlying conditions causing overt (concentric) hypertrophy, like hypertension or aortic valve stenosis [11,13,17,20]. Increased torsion is generally regarded as the result of impaired contraction of predominantly subendocardial myofibers (due to -relative- hypoperfusion of the thickened wall), leading to diminished counteraction of contracting epicardial fibers, which have a longer lever arm [8,17]. Remarkably, non-hypertrophied HCM carriers show similar contraction patterns including a relative increase in LV torsion with respect to subendocardial circumferential contraction (e.g. increased TECS-ratio). It was expected that, due to the elevated ejection fraction in carriers, torsion and subendocardial circumferential strain (which is related to ejection volume) values would show parallel increments, resulting in unaltered TECS-ratio. Apparently,

impairment of subendocardial contraction of myofibers changed the balance between torsion and ejection in mutation carriers irrespective of LV wall thickness.

A variety of disease-related morphological and functional alterations could have attributed to this finding. Although currently unknown, changes in transmural distribution and/or angulation of subendocardial myofibers might have influenced regional contraction patterns in carriers. Besides, perturbations of myocardial perfusion cannot be ruled out, since studies in HCM hearts revealed abnormalities in small intramural coronary arteries and subendocardial arterioles [22,23]. A similar observation of increased LV torsion with unaltered circumferential strain in asymptomatic Type I Diabetes Mellitus patients without morphological evidence of cardiac disease [37], contributes to the idea that intrinsic disease-related pathology (e.g. small vessel disease was not ruled out) might be responsible for differences in myocardial deformation. Except for myocardial disarray and/or disturbed regional myocardial perfusion as potential explanations for the relatively impaired subendocardial shortening, other factors might be affecting LV torsion in HCM mutation carriers. The difference in TECS-ratio was less pronounced than the difference in LV torsion alone (Figure 2). This is in line with (slightly) increased ejection. Furthermore, rises in systolic and diastolic torsional rates [35,38,39] under resting conditions (e.g. normal blood pressure and heart rate) were found, suggesting that hearts of carriers are in a hypercontractile state at baseline. On the basis of in vitro studies with recombinant mutant sarcomeric proteins and transgenic animal models it has been proposed that HCM mutations in sarcomeric proteins cause hypercontractility [40]. Hence, the in vivo changes in cardiac performance in mutation carriers found in the present study may be a first indication of altered sarcomeric function.

### ***Limitations and clinical implications***

The number of patients enrolled in the study is limited, and therefore results should be interpreted with care. Nevertheless, the data indicate that significant changes in LV torsion are present in HCM mutation carriers. Besides, not all control subjects were genetically screened for HCM mutations, which theoretically might have biased results, although prevalence is rather low for the general population. Finally, since HCM is associated with an abundance of defects in sarcomeric genes, findings in carriers with only two types of mutations might not be entirely representative for the general HCM population. To clarify the meaning and potential clinical implications of increased torsional values in HCM carriers, we compared our findings with a group of 10 aged matched patients ( $44 \pm 8$  years) with manifest HCM.

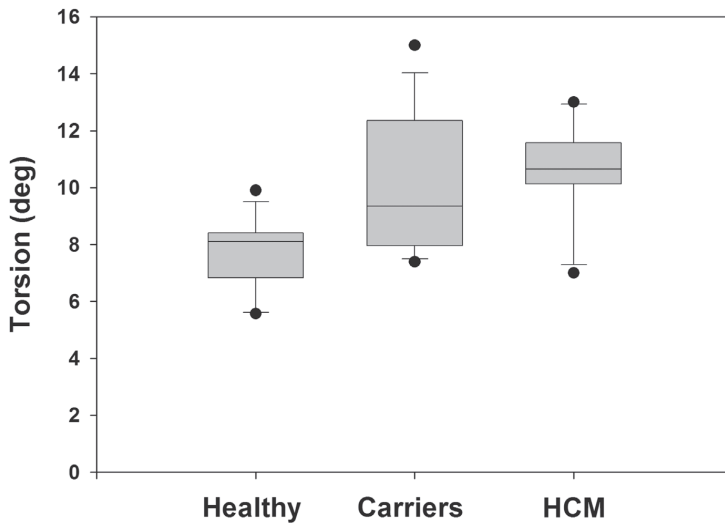

Figure 5. Box plots displaying the differences in torsion (A) and TECS (B) between healthy controls, carriers and manifest HCM patients. There is a gradual increase in LV torsion visible from controls towards HCM patients.



As Figure 5 outlines, manifest HCM patients have elevated torsion and TECS with respect to controls and carriers, with mean values of  $10.6 \pm 1.6^\circ$  and  $0.64 \pm 0.13^\circ/\%$ , respectively. Carriers have values in between controls and patients with manifest HCM, indicating that the hearts of carriers show deformational alterations preceding the development of hypertrophy. This suggests that the mutation carriers are in a transitional phase towards manifest HCM, although future prospective studies are needed to verify this hypothesis. Early recognition of the abnormality in LV contraction might imply a closer monitoring of these patients at different timeframes. Besides, targeted drug therapy might be applied, aimed at delaying or preventing wall thickening and associated symptoms.

## **Conclusion**

This study demonstrates that increased torsional deformation already exists in healthy mutation carriers, even in the absence of hypertrophy. Although the exact underlying mechanisms are currently unknown, we speculate that disease related subendocardial dysfunction might be responsible for alterations in torsion.

## References

1. Greaves SC, Roche AH, Neutze JM, Whitlock RM, Veale AM. Inheritance of hypertrophic cardiomyopathy: a cross sectional and M mode echocardiographic study of 50 families. *Br Heart J* 1987;58:259-266.
2. Maron BJ, Nichols PF, Pickle LW, Wesley YE, Mulvihill JJ. Patterns of inheritance in hypertrophic cardiomyopathy: Assessment by m-mode and two-dimensional echocardiography. *Am J Cardiol* 1984;53:1087-1094.
3. Dong SJ, MacGregor JH, Crawley AP, et al. Left ventricular wall thickness and regional systolic function in patients with hypertrophic cardiomyopathy. A three-dimensional tagged magnetic resonance imaging study. *Circulation*. 1994;90:1200-1209.
4. Ennis DB, Epstein FH, Kellman P, Fananapazir L, McVeigh ER, Arai AE. Assessment of regional systolic and diastolic dysfunction in familial hypertrophic cardiomyopathy using MR tagging. *Magn Reson Med*. 2003;50:638-642.
5. Nagueh SF, McFalls J, Meyer D, et al. Tissue Doppler imaging predicts the development of hypertrophic cardiomyopathy in subjects with subclinical disease. *Circulation*. 2003;108:395-398.
6. Streeter DD, Spotnitz HM, Patel DP, Ross J, Sonnenblick EH. Fiber orientation in canine left ventricle during diastole and systole. *Circ Res* 1969;24:339-347.
7. Sengupta PP, Krishnamoorthy VK, Korinek J, et al. Left ventricular form and function revisited: applied translational science to cardiovascular ultrasound imaging. *J Am Soc Echocardiogr* 2007;20:539-551.
8. Arts T, Reneman RS, Veenstra PC. A Model of the Mechanics of the Left Ventricle. *Ann Biomed Eng* 1979;7:299-318.
9. Arts T, Meerbaum S, Reneman RS, Corday E. Torsion of the left ventricle during the ejection phase in the intact dog. *Cardiovasc Res* 1984;18:183-193.
10. Aelen FWL, Arts T, Sanders DGM, et al. Relation between torsion and cross-sectional area change in the human left ventricle. *J Biomechanics* 1997;30:207-212.
11. Delhaas T, Kotte J, Van der Toorn A, Snoep G, Prinzen FW, Arts T. Increase in Left Ventricular Torsion-to-Shortening Ratio in Children With Valvular Aortic Stenosis. *Magn Res Med* 2004;51:135-139.
12. Lumens J, Delhaas T, Arts T, Cowan BR, Young AA. Impaired subendocardial contractile myofiber function in asymptomatic aged humans, as detected using MRI. *Am J Physiol: Heart Circ Physiol* 2006;291:1573-1579.
13. Nagel E, Stuber M, Burkhard B, et al. Cardiac rotation and relaxation in patients with aortic valve stenosis. *Eur Heart J* 2000;21:582-589.
14. Nagel E, Stuber M, Lakatos M, Scheidegger MB, Boesiger P, Hess OM. Cardiac rotation and relaxation after anterolateral myocardial infarction. *Coron Artery Dis* 2000;11:261-267.

15. Paetsch I, Föll D, Kaluza A, et al. Magnetic resonance stress tagging in ischemic heart disease. *Am J Physiol: Heart Circ Physiol* 2005;288:2708-2714.
16. Sandstede JJW, Johnson T, Harre K, et al. Cardiac systolic rotation and contraction before and after valve replacement for aortic stenosis: A myocardial tagging study using MR imaging. *Am J Roentgenol* 2002;178:953-958.
17. Van der Toorn A, Barenbrug P, Snoep G, et al. Transmural gradients of cardiac myofiber shortening in aortic valve stenosis patients using MRI tagging. *Am J Physiol: Heart Circ Physiol* 2002;283:1609-1615.
18. Rüssel IK, Götte MJW, Bronzwaer JG, Knaapen P, Paulus WJ, van Rossum AC. Left Ventricular Torsion: An Expanding Role in the Analysis of Myocardial Dysfunction. *J Am Coll Cardiol* 2009;2:648-655.
19. Kang SJ, Lim HS, Choi BJ, et al. Longitudinal strain and torsion assessed by two-dimensional speckle tracking correlate with the serum level of tissue inhibitor of matrix metalloproteinase-1, a marker of myocardial fibrosis, in patients with hypertension. *J Am Soc Echocardiogr* 2008;21:907-911.
20. Young AA, Kramer CM, Ferrari VA, Axel L, Reickeck N. Three-Dimensional Left Ventricular Deformation in Hypertrophic Cardiomyopathy. *Circulation* 1994;90:854-867.
21. Factor SM, Butany J, Sole MJ, Wigle ED, Williams WC, Rojkind M. Pathologic fibrosis and matrix connective tissue in the subaortic myocardium of patients with hypertrophic cardiomyopathy. *J Am Coll Cardiol* 1991;17:1343-1351.
22. Maron BJ, Sato N, Roberts WC, Edwards JE, Chandra RS. Quantitative analysis of cardiac muscle cell disorganization in the ventricular septum. Comparison of fetuses and infants with and without congenital heart disease and patients with hypertrophic cardiomyopathy. *Circulation* 1979;60:685-696.
23. Schwartzkopff B, Mundhenke M, Strauer BE. Alterations of the architecture of subendocardial arterioles in patients with hypertrophic cardiomyopathy and impaired coronary vasodilator reserve: a possible cause for myocardial ischemia. *J Am Coll Cardiol* 1998;31:1089-1096.
24. Shirani J, Pick R, Roberts WC, Maron BJ. Morphology and significance of the left ventricular collagen network in young patients with hypertrophic cardiomyopathy and sudden cardiac death. *J Am Coll Cardiol* 2000;35:36-44.
25. Tanaka M, Fujiwara H, Onodera T, et al. Quantitative analysis of narrowings of intramyocardial small arteries in normal hearts, hypertensive hearts, and hearts with hypertrophic cardiomyopathy. *Circulation*. 1987;75:1130-1139.
26. Alders M, Jongbloed R, Deelen W, et al. The 2373insG mutation in the MYBPC3 gene is a founder mutation, which accounts for nearly one-fourth of the HCM cases in the Netherlands. *Eur Heart J* 2003;24:1848-1853.
27. Jongbloed RJ, Marcelis CL, Doevendans PA, et al. Variable clinical manifestation of a novel missense mutation in the alpha-tropomyosin (TPM1) gene in familial hypertrophic cardiomyopathy. *J Am Coll Cardiol* 2003;41:981-986.

28. Germans T, Wilde AAM, Dijkmans PA, et al. Structural Abnormalities of the Inferoseptal Left Ventricular Wall Detected by Cardiac Magnetic Resonance Imaging in Carriers of Hypertrophic Cardiomyopathy Mutations. *J Am Coll Cardiol* 2006;48:2518-2523.
29. Germans T, Gotte MJ, Nijveldt R, et al. Effects of aging on left atrioventricular coupling and left ventricular filling assessed using cardiac magnetic resonance imaging in healthy subjects. *Am J Cardiol* 2007;100:122-127.
30. Paelinck BP, Lamb HJ, Bax JJ, van der Wall EE, de Roos A. MR flow mapping of dobutamine-induced changes in diastolic heart function. *J Magn Reson Imaging*. 2004;19:176-181.
31. Zwanenburg JJM, Kuijter JPA, Marcus JT, Heethaar RM. Steady state free precession with myocardial tagging: CSPAMM in a single breathhold. *Magn Res Med* 2003;49:722-730.
32. Rüssel IK, Götte MJW, Kuijter JPA, Marcus JT. Regional assessment of left ventricular torsion by CMR tagging. *J Magn Reson Imaging* 2008;10:26.
33. Tecelao SR, Zwanenburg JJM, Kuijter JPA, Marcus JT. Extended harmonic phase tracking of myocardial motion: improved coverage of myocardium and its effects on strain results. *J Magn Reson Imaging* 2006;23:682-690.
34. Osman NF, Kerwin WS, McVeigh ER, Prince JL. Cardiac motion tracking using CINE harmonic phase (HARP) magnetic resonance imaging. *J Magn Reson Imaging* 1999;42:1048-1060.
35. Notomi Y, Martin-Miklovic MG, Oryszak SJ, et al. Enhanced Ventricular Untwisting During Exercise; A Mechanistic Manifestation of Elastic Recoil Described by Doppler Tissue Imaging. *Circulation* 2006;113:2524-2533.
36. Zwanenburg JJM, Gotte MJW, Kuijter JPA, Heethaar RM, van Rossum AC, Marcus JT. Timing of cardiac contraction in humans mapped by high-temporal-resolution MRI tagging: Early onset and late peak of shortening in the lateral wall. *Am J Physiol: Heart Circ Physiol* 2004;286:1872-1880.
37. Chung J, Abraszewski P, Yu X, et al. Paradoxical increase in ventricular torsion and systolic torsion rate in type 1 diabetic patients under tight glycemic control. *J Am Coll Cardiol* 2006;47:384-390.
38. Buchalter MB, Rademakers FE, Weiss JL, Rogers WJ, Weisfeldt ML, Shapiro EP. Rotational deformation of the canine left ventricle measured by magnetic resonance tagging: effects of catecholamines, ischemia, and pacing. *Cardiovasc Res* 1994;28:629-635.
39. Rademakers FE, Buchalter MB, Rogers WJ, et al. Dissociation between left ventricular untwisting and filling - Accentuation by catecholamines. *Circulation* 1992;85:1572-1581.
40. Ahmad F, Seidman JG, Seidman CE. The genetic basis for cardiac remodeling. *Annu Rev Genomics Hum Genet* 2005;6:185-216.