

VU Research Portal

Novel Regenerative Strategies For The Treatment Of Intervertebral Disc Herniation

Bron, J.L.

2012

document version

Publisher's PDF, also known as Version of record

[Link to publication in VU Research Portal](#)

citation for published version (APA)

Bron, J. L. (2012). *Novel Regenerative Strategies For The Treatment Of Intervertebral Disc Herniation*. [PhD-Thesis - Research and graduation internal, Vrije Universiteit Amsterdam].

General rights

Copyright and moral rights for the publications made accessible in the public portal are retained by the authors and/or other copyright owners and it is a condition of accessing publications that users recognise and abide by the legal requirements associated with these rights.

- Users may download and print one copy of any publication from the public portal for the purpose of private study or research.
- You may not further distribute the material or use it for any profit-making activity or commercial gain
- You may freely distribute the URL identifying the publication in the public portal ?

Take down policy

If you believe that this document breaches copyright please contact us providing details, and we will remove access to the work immediately and investigate your claim.

E-mail address:

vuresearchportal.ub@vu.nl

6

Biomechanical and in vivo evaluation of experimental closure devices of the annulus fibrosus designed for a goat nucleus replacement model.



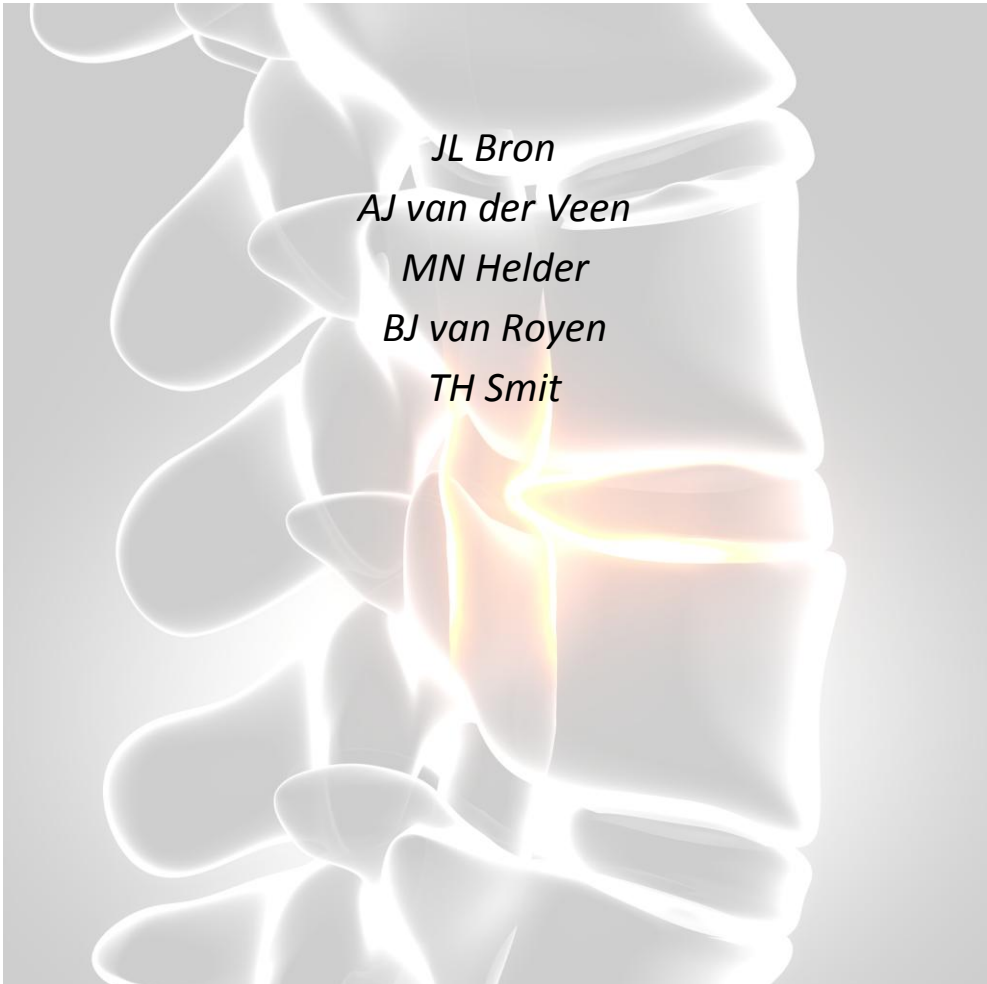

JL Bron

AJ van der Veen

MN Helder

BJ van Royen

TH Smit

Abstract

Promising strategies are being developed to replace or regenerate the herniated nucleus pulposus. However, clinical efficacy of these methods has still to be addressed, and the lack of appropriate annulus closure techniques is increasingly being recognised as a major limiting factor. In the current study, in vitro and in vivo evaluation of novel annulus closure devices (ACDs) was performed. These devices are intended to be used in adjunct to nucleus replacement therapies in an experimental goat study. After a standardised discectomy had been performed, different ACDs were implanted solely or in addition to a collagen nucleus replacement implant. Biomechanical effects and axial failure load were assessed in vitro and followed by in vivo evaluation in a goat model. On axial compression, the average axial failure load for ACDs with four barb rings was significantly higher compared to the implants with five barb rings. The increased range of flexion–extension and latero-flexion observed after discectomy were restored to the normal range after implantation of the implants. Positive findings with the four-ring ACD were confirmed in goats after a follow-up of 2 weeks in vivo. However, after 6 weeks most implants (n = 16) showed signs of destruction and displacement. Although there seemed to be a tendency towards better results when ACDs were placed in addition to the nucleus replacements, these differences were not statistically significant. Moreover, two endplate reactions extending into the subchondral bone were observed, most likely due to continuous friction between the ACD and the vertebrae. Although current results are encouraging first steps towards the development of an efficient ACD for animal models, further optimisation is necessary. Current results also show that one cannot rely on in vitro biomechanical studies with annulus closure techniques, and these should always be confirmed in vivo in a large animal model.

Introduction

The lack of effective strategies to deal with the damaged annulus fibrosus (AF) may currently be recognised as one of the major limiting factors for successful intervertebral disc engineering after herniation [7, 8, 10, 11, 26]. During the last decade, increasing knowledge and technical advancements in the field of tissue engineering have resulted in numerous promising strategies to replace or regenerate the nucleus pulposus (NP) [11, 19]. None of these advancements, however, has yet resulted in a clinically proven effective therapy [12, 24]. Since optimal regeneration of the NP should result in a restoration of the physiological high intradiscal pressure, the surrounding AF is generally of too inferior quality to withstand these forces [15]. In patients treated for disc herniation, there is often a loss of annulus tissue, restricting the potential of sutures and glues [1, 12]. These materials have limited strength, and the annulus usually has to be closed under tension. Tissue engineering strategies of the AF that deal with the ‘gap’ due to loss of AF tissue are currently being developed. However, the attempts are mainly directed towards the engineering of native AF tissue, especially in the long term, instead of providing instant mechanical strength after surgery [5]. These AF tissue engineering attempts are therefore not ready to be used in adjunct nucleus replacement strategies.

In this chapter, we investigate experimental ACDs, designed to be used in adjunct to nucleus replacement therapies in a goat model. These devices are primarily intended to enable the study of nucleus replacement therapies in animal models. However, the findings may also reveal valuable information for the development of human annulus closure devices. The purpose of the implants is to provide immediate mechanical support without affecting the nucleus replacement therapy or spinal biomechanics. Biomechanical and *in vivo* evaluation of the ACDs were performed in a goat model, both solely and in addition to a collagen nucleus replacement matrix that has been described earlier [12, 24].

Materials and methods

Nucleus replacement model

A standardised discectomy procedure was developed, intended to allow the evaluation of novel nucleus replacement therapies in vivo. The procedure was designed for, and performed on mature Dutch female goat intervertebral discs. Initially, the NP is evacuated with custom-made instruments (Fig. 1a). These instruments consist of tubes with increasing diameter, which are used to make an entry site laterally into the AF. Via the largest tube, with an outer diameter of 3 mm, instruments are inserted to evacuate the NP. The discectomy was always performed as complete as possible without damaging the AF or the endplates, and the result was judged by the surgeon before continuation. After evacuation, the disc space is filled with a dense collagen implant (NuRes, Arthro Kinetics AG, Esslingen, Germany) that has been described previously [6]. Shortly, collagen gel is polymerised after which the density is increased by plastic compression. The chosen density was 25% w/w of collagen, which has a stiffness comparable to the native NP. For this study, the collagen matrix was prepared in a 'snake'-like shape (diameter 2.5 mm, length 30 mm, volume $\sim 0.6 \text{ cm}^3$), allowing implantation via the tubes (Fig. 1b). After insertion of the collagen implant, the annulus defect was closed with one of the four different versions of a polyethylene closure device described below. (A more detailed description of the model is presented in: addendum 1)

Annulus closure devices (ACDs)

We first performed extensive preliminary testing, using the same set up for axial compression as described below (see "Biomechanical evaluation"). These pilot experiments (data not shown) were intended to determine the optimal shape and dimensions of the annulus closure devices (Fig. 2a). All devices were intended to close a standardised 3-mm circular defect in the AF of the goat intervertebral disc, as described above. Four devices were further evaluated in the current study (Fig. 2b) since they were found to withstand axial compression forces over 1,000 N. These four ACDs were composed of polyethylene and consisted of a core (diameter 1.3 or 1.5 mm) with four or five barb rings that have a maximum diameter of 3.5 mm (Fig. 2b). The ACDs were introduced into the AF till all barb

rings were inside the defect. The back end of ACDs was used to hold the implants during implantation, and this was cut after implantation (Fig. 2c).

Intradiscal pressure calibration measurements

In order to determine the relation between the applied load and the pressure inside the goat intervertebral disc, we first performed pressure measurements. This information is essential to be sure whether the resulting pressures of the applied loads in the current study are comparable to the intradiscal pressures known from studies *in vivo*. For these calibration experiments, the lumbar spine (L1–L6) of a goat, derived from a local abattoir, was meticulously cleaned of soft tissues. The posterior elements were left intact. The spine was separated into three separate motion segments by incision of the discs between L2–L3 and L4–L5. The ends of the vertebrae were embedded in a low melting point bismuth alloy, and the motion segments were placed in upright position in the biomechanical testing apparatus (Instron, Norwood, MA, USA). First, a pressure needle was inserted anteriorly into the core of each disc. Next, a load was applied increasing with 50 N/s to a maximum of 1,000 N or a maximum of 3 MPa as measured by the needle, whatever came first (higher pressures would result in irreversible needle damage). Both the values for load and pressure were documented. The measurements were repeated two times with the needle inserted via both lateral sides of the discs.



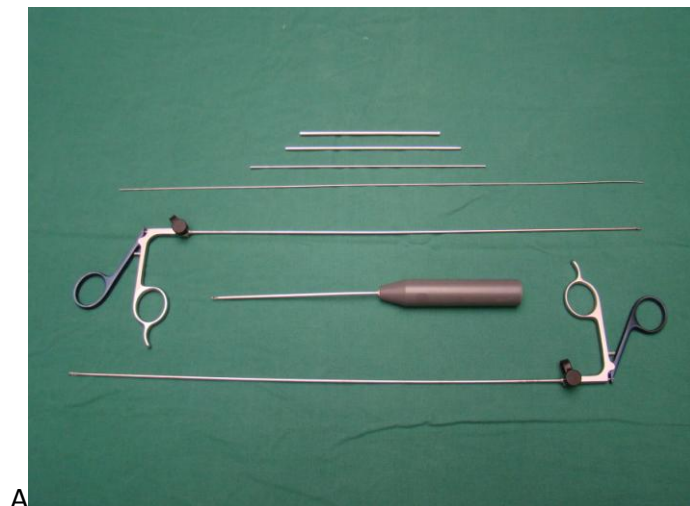

A



B

Figure 1: Image of the instruments (a) used for evacuation of the nucleus pulposus containing rongeurs, tubes, a guide wire (for penetration of the annulus fibrosus) and a 'spoon'-like instrument. The largest tube has an outer diameter of 3 mm and an inner diameter of 2.5 mm, through which the other instruments and collagen implant can be introduced. b The collagen implant and the end of the insertion tube

Biomechanical evaluation

Biomechanical experiments were performed prior to the *in vivo* study on spinal segments, derived from the local abattoir. Using the same set up as described with the pressure experiments, the axial failure loads of different ACDs were tested using the standardised nucleus replacement model. After the implants were inserted, an axial compression load was applied to a maximum of 5,000 N. The experiments were ended when failure, considered as the leakage of the collagen implant or extrusion of closure devices, was observed. Each ACD was tested on three different motion segments (L1–L2, L3–L4 and L5–L6). For every experiment a freshly dissected spinal segment was used. In addition to the failure experiments, the effects of the implants on the biomechanical behaviour of the motion segments were investigated. These experiments were mainly performed to exclude undesired effects on the range of latero-flexion or flexion–extension due to the ACDs and to assess the possibility of the implants to restore the effects after discectomy. After fixation in bismuth, 12 motion segments (four of each different level) were multidirectionally tested using a four-point flexion–extension set up and the instron 8872 testing machine (Instron Corp., Norwood, MA, USA). The motion segments were submitted to four cycles of flexion–extension and latero-flexion under a maximum moment of 2 Nm at a speed of 1°/s. Specimens were tested before discectomy (native), after discectomy and with both implants (nucleus implant and the four rings 1.5 mm ACD) inside. During all experiments, the segments were kept moisturised by wrapping with surgical gauze drowned in 0.9% saline. Force–deformation data acquisition was performed for each direction through materials testing software (Fast Track 2, Instron Corp., Norwood, MA, USA). The range of motion-data of the third cycle of the tests was used for further calculation. The mean changes in the range of motion after discectomy and implantation of both implants were calculated as ratios compared to native values (treatment over control).

In vivo evaluation

Surgical procedure and animal care were performed in compliance with the regulations of the Dutch legislation for animal research, and the Animal Ethics Committee of the VU University Medical Center approved the protocol. Ten goats were sedated with 10 mg/kg ketamine and 1.5 mg atropine intramuscularly, followed by 0.4 mg/kg etomidate intravenously. General anaesthesia was

maintained with 4 µg/kg fentanyl per hour, 0.3 mg/kg midazolam per hour and 1.5–2.5% isoflurane. Before surgery, standardised lateral thoracolumbar roentgenograms were obtained. A dorsal paravertebral incision was made. The IVDs were identified using a left retroperitoneal approach and exposed after mobilisation of the psoas muscle. Level determination was performed by identification of the lowest rib. Two discectomies, as described above, were randomly performed over the levels T13–L1, L2–L3 or L4–L5. At one of these levels, the collagen nucleus implant was inserted after evacuation of the NP, followed by closure of the annulus defect with the ACD (sterilised by γ -irradiation). At the other level the plug was inserted solely. Two variants of the ACDs were used in the 6-week follow-up group: four goats received implants with a core diameter of 1.3 mm, the remainder with a core diameter of 1.5 mm. The number (four) and diameter (3.5 mm) of the barb rings was the same for all implants. Two of the goats were terminated by an overdose pentobarbital after 2 weeks and the remaining eight goats after 6 weeks. The latter group returned to their habitual environment from 1 week postoperative until 1 week prior to the autopsy. Evaluation was similar for all goats. After termination, the lumbar spines of the goats were harvested, and magnetic resonance imaging (MRI) of the explants was performed within 2 h. Hereafter, all soft tissue was removed, and careful macroscopic inspection was performed. Finally, a band saw was used to obtain transversal slices of the discs for macroscopic inspection. Both, macroscopic examination and MR Imaging were used to determine the position of the ACDs.

The position was classified as “in situ”, partially displaced (maximum of two barb rings outside the AF), or fully displaced (at least two barb rings outside the AF).

Statistics

To calculate differences between different implant groups, the Student T test was used.



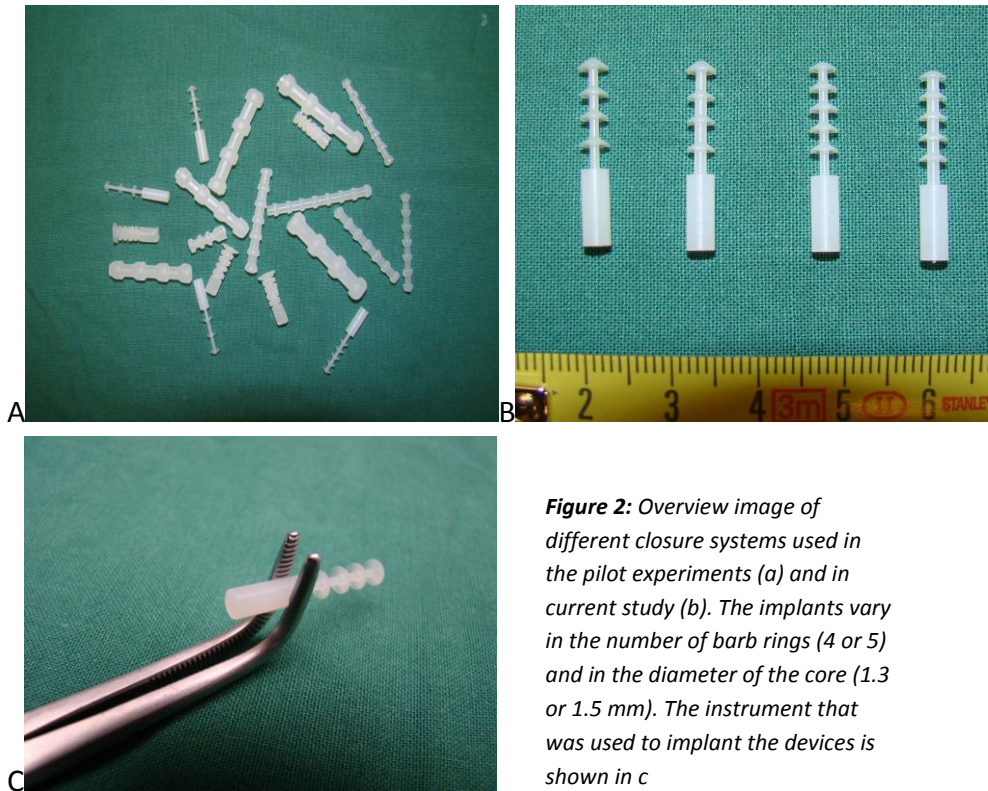

Results

Pressure calibration measurements

The relation between the applied load and the pressure inside the three discs is shown in Fig. 3. A load of 600 N corresponds with an intradiscal pressure of 3 MPa. No effect was observed by changing the place of needle insertion from anterior to lateral, indicating that hydrostatic pressure was present within the entire NP.

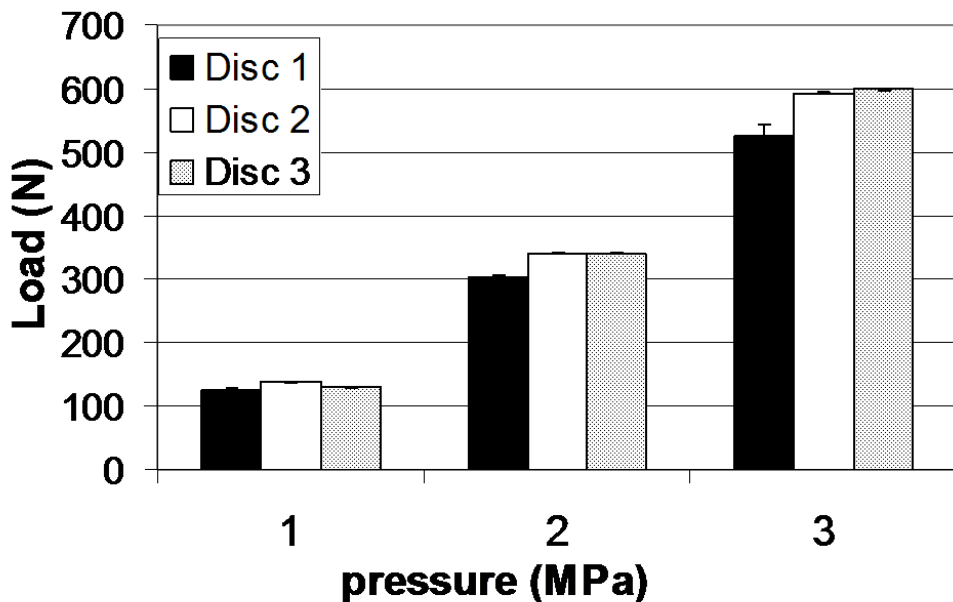

Figure 3: Relation between the applied axial load and pressure measured inside the discs. Each bar represents the mean of three measurements: insertion of the needle via anterior or from both lateral sides

Biomechanical evaluation

All four annulus closure devices showed a mean axial failure load of at least 1,000 N (Fig. 4), which equals a pressure of approximately 5 MPa (as deduced from the results of the pressure experiments). The ACDs with four barb rings performed much better than the devices with five barb rings (Fig. 4). There was no difference in failure loads between devices with a 1.3 or 1.5 core diameter (data not shown). However, application of the devices with a 1.3-mm core was sometimes difficult since the implants easily buckled during implantation. The results from the flexion–extension and latero-flexion experiments are shown in Fig. 5. The bars represent the mean changes with respect to the native values (ratio). The range of both latero-flexion and flexion–extension significantly increased after the discectomy. The increase was much higher for flexion–extension (59%) compared to latero-flexion (17%). After implantation of the ACDs and nucleus implants, the range of motion was restored to normal values both for flexion–extension and

lateroflexion. Based on these results, revealing a sufficiently high axial failure load and a lack of undesired effects of the ACD on the range of motion, continuation towards animal experiments was judged feasible, and they were thus performed.

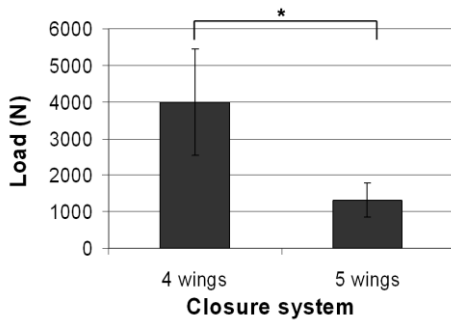

Figure 4: Failure loads of annulus closure system with four or five barb rings. The implants with four barb rings have a significantly higher ($p<0.05$) failure load compared to the implants with five barb rings. Each bar represents the mean of three measurements in three different segments (L1–L2, L3–L4 and L5–L6)

Range of Motion

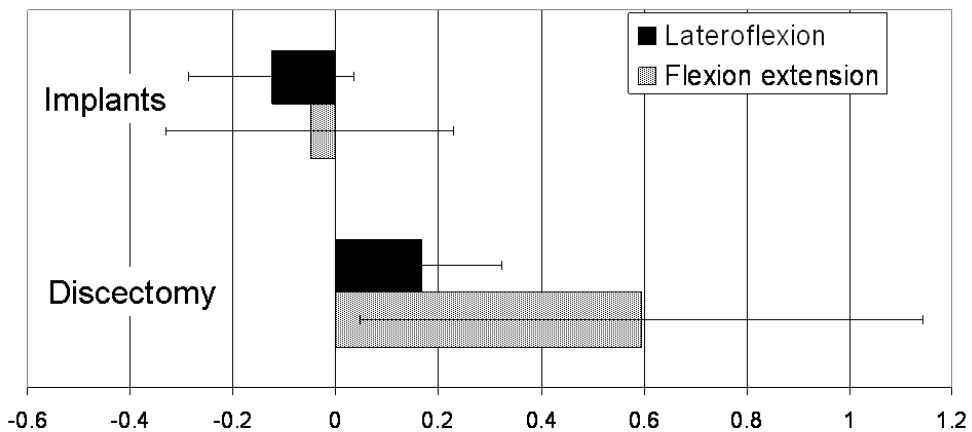

Figure 5: Graphic showing the results of flexion–extension and lateroflexion experiments. The motion segments were tested native, after discectomy and after implantation of the implants. The values after discectomy and with the implants are shown as fractions change compared to the native values. After discectomy, a significant increase ($p<0.05$) in both values was observed. After implantation of the nucleus and annulus implants, no significant changes compared to native values were observed. Importantly, the ACD does not significantly reduce latero-flexion

In vivo experiments

All goats recovered well from surgery and no per- or postoperative complications were observed. Two weeks after implantation of the ACDs (all have four barb rings, 1.5-mm core diameter), no displacement of the annulus closure devices in either animal with or without the nucleus replacement was observed. This was deduced from MR images and confirmed by macroscopic examination (Fig. 6). Based on these results, a study with longer follow up was initiated. The results after 6-week follow-up were not as successful as shown in Table 1. Only two of the closure devices remained in situ, both in the NP replacement group (Fig. 7). Seven of the closure devices were partially displaced (less than two barb rings) and seven were fully displaced. There are no statistical differences between the groups although there is a tendency towards better results when the closure devices are combined with the collagen implants. All ACDs revealed signs of severe plastic deformation, especially of the barb rings. This is also the case for both closure devices that remained in situ (Fig. 7). Two endplate reactions were observed, irrespective whether NP replacement was performed (Fig. 8). MRI proved to be especially valuable to determine the position of fully displaced ACDs and to observe the extent of the endplate reactions. Careful examination of the MR images confirmed that the ACDs are located in the centre of the reaction in both cases (Fig 9).

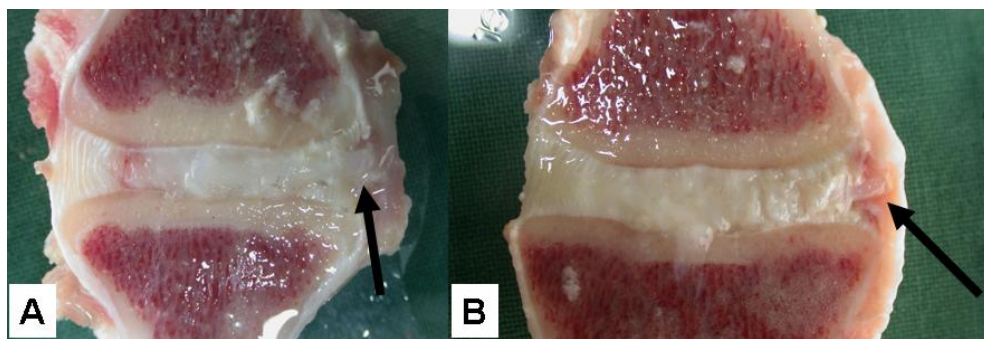

Figure 6: Macroscopic images of two intervertebral discs treated with the annulus closure system after 2-week follow-up. A: A disc treated with the addition of a collagen nucleus replacement, B a disc treated with the ACD solely. The arrows show the ends of the implants. The remnants of NP tissue are very much swollen by the water used to cool the sawing blade. Due to the sawing, the collagen implant has also been washed out, and is therefore not visible in A.

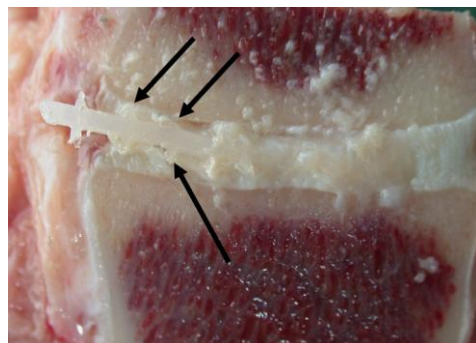

Figure 7: Image of one of the implants that was still *in situ* after 6-week follow-up. There are clear signs of destruction visible at the barb rings of the implant (arrows).

Table 1 The results of the annulus closure devices after 6-week follow-up

	In situ	Partial displaced	Displaced
ACD 1		1	3 ^a
ACD 2		1	3
ACD 1 + collagen	2	1	1
ACD 2 + collagen		4 ^a	

In situ refers to the absence of any displacement compared the implanted position. "Partial displaced" refers the displacement with a maximum of two barb rings outside the annulus fibrosus, whether "displaced" refers to a displacement of at least two wings outside the IVD

ACD 1 annulus closure device with 1.5 mm core, ACD 2 annulus closure device with 1.3 mm core

^a One endplate reaction was observed in the concerning group

Discussion

The need for annulus closure methods in addition to nucleus replacement strategies is increasingly being recognised [3–5, 13, 20]. Wilke et al. [24] showed that a collagen scaffold allows restoration of disc height and stability after herniation in vitro. However, the absence of an appropriate annulus closure technique limits the potential and applicability in vivo. These authors also showed that glues, sutures or a combination of both are insufficient to provide sufficient containment of a collagen scaffold [12]. This agrees with the findings in scientific literature, in which an appropriate closure method has never been documented thus far [1, 4]. In the current study, we found excellent results with experimental ACDs in vitro and after 2-week follow-up in vivo. However, after 6 weeks, the majority of the implants showed signs of migration and deformation. Since the barb rings should gain adhesion into the layers of the annulus, it is not surprising that their destruction results in implant extrusion. The ACDs in the goats after 2-week follow-up showed only mild signs of damage. During these 2 weeks the goats stayed in the shed of the university animal facilities and were recovering from the surgeries. In this period, the animals might behave more quiescent than they usually do. Between the second and sixth week after the surgeries, the goats are fully recovered. The animals return to the farm and regain their usual activities. This may result in increasing forces on the implants, and when the damage to the barb rings accumulates to a certain level, the implants start to displace. The former agrees with the finding that those implants that were fully extruded were also the most damaged ones. The damage should have occurred prior to the moment of extrusion since the implants are located in the soft tissue directly adjacent to the disc, where no direct mechanical stresses are encountered.

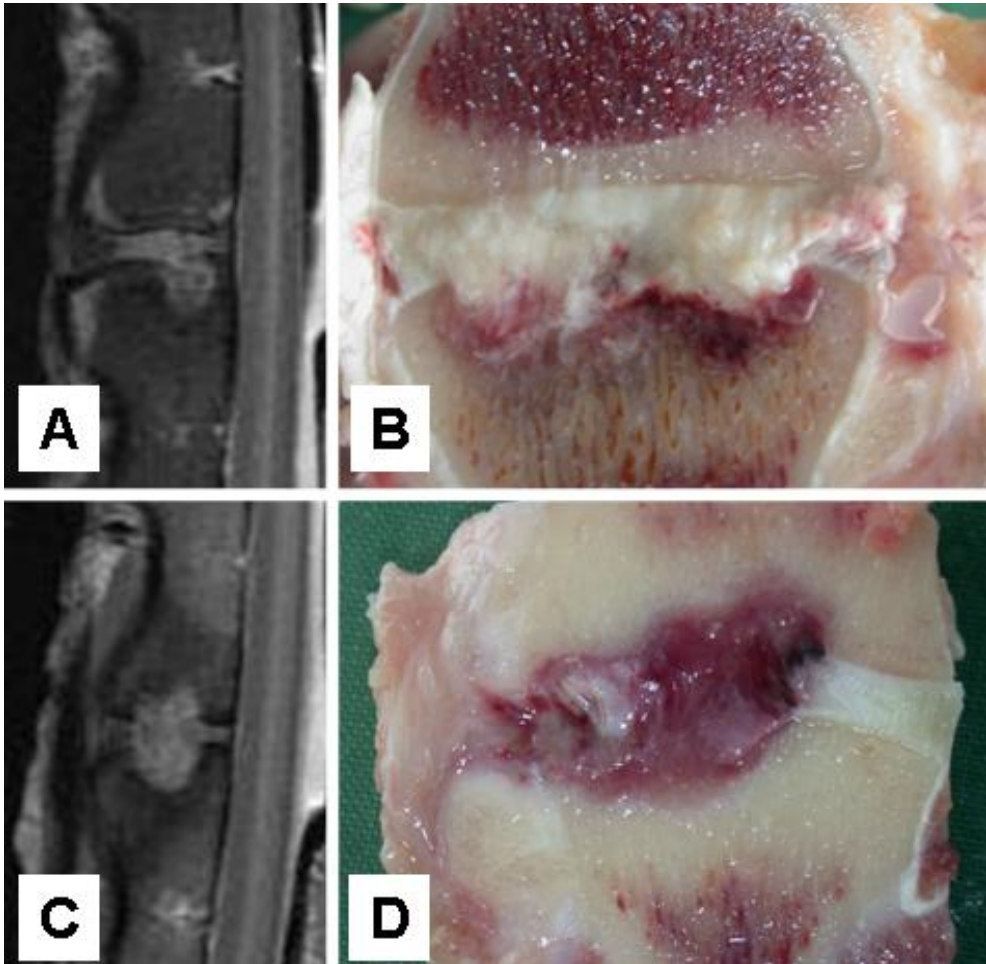

Figure 8: MRI and macroscopic images of the two levels in which endplate reaction were encountered. Images a and b are of a level that was treated with an annulus closure system solely, and the reaction is mainly located at a single endplate. Images c and d are of a level treated with the closure system combined with the collagen nucleus replacement implant. The reaction in this goat is located at both endplates and extends into the subchondral space.

Two of the implants even provoked a severe osteolytic reaction extending through the endplates into the subchondral bone. This reaction was observed in both groups, with and without a collagen implant, and it seems therefore not likely that the reaction was caused by the latter. Most probably the reactions are the result of the friction described above, which has resulted in pressure necrosis of the endplates. Another option, however less likely, may be that the endplates were damaged during surgery, and that leakage of nucleus material into the

subchondral bone provoked the reaction. The potential for nucleus material, which normally does not encounter immune reactive cells due to the absent vascularisation in the disc space, to initiate such a reaction has been hypothesised earlier [2].

To prevent failure and endplate reactions, the design, dimensions and stiffness of the closing devices can be altered. Current devices were fabricated from polyethylene, which was used for its known biocompatibility. Polyethylene, however, is a rather stiff material, and friction between the barb rings and endplates might therefore have resulted in the observed reaction [18]. Taking a less stiff material would have decreased the risk, but might probably result in lower mechanical expulsion strength. The shape of the implants, especially of the barb rings, deserves attention in further optimisation of the closure devices. We performed several pilot experiments with different designed devices, but the current shape showed the highest resistance to forces. We do not know, however, why implants with four barb rings performed so much better than implants with five barb rings.

The dimensions of the closure devices can also be adjusted. Intradiscal pressure results in forces on the implants that are dependent of diameter and length. We always made a standardised circular defect of 3 mm in the annulus, and the diameter of the barb rings of the implants was 3.5 mm. The ring diameter was chosen to promote adherence between the annulus layers. A larger diameter would have increased this adherence, but would also have resulted in larger expulsion forces from the pressurised NP and subsequent failure at lower axial compression forces. The expulsion forces on the ACD depend on its cross-sectional diameter, whereas the friction forces only depend on the circumference. In addition, regarding the disc height of the goat (4–5 mm), a larger diameter could also result in continuous contact between the implant and both endplates, increasing the risk of adverse reactions and ring damage.

Although current biomechanical study results did not show a significant effect on latero-flexion, a tendency towards some small restriction could already be observed. Decreasing the diameter of both the defect and barb rings might therefore have been preferred from a mechanical viewpoint and from the aim to

reduce contact with the endplate. Unfortunately, this was currently not possible regarding the diameter of the nucleus implants. The length of the ACDs was maximally 15 mm (between front of the first and the back of the last barb ring), and this length was chosen since it always covers the whole lateral annulus. For some goats, however, a smaller length would have been sufficient, but this can only be judged afterwards at macroscopic evaluation. If current closure systems would have passed the animal experiments, a decrease of the lengths to allow more space for the nucleus replacements could have been evaluated.

The main goal of the biomechanical experiments was to predict failures of the ACDs. We did not study torsion since the forces would be mainly distributed through the facet joints with only a marginal increase of the intradiscal pressure [21]. We found an axial load of 600 N to correspond to an intradiscal pressure of approximately 3 MPa. The applied load will be partially distributed through the annulus parts of the discs and/or posterior elements. We performed these experiments to allow comparison of the forces known from pressure measurements *in vivo*. A few studies have been performed measuring the pressure inside the human intervertebral disc *in vivo* [16, 17]. Wilke et al. [25] found a maximum intradiscal pressure of 2.3 MPa during the lifting of 20 kg combined with flexion–extension forward. From our own *in vivo* measurements in goats we know that the axial load can rise up to 900 N [9]. According to current pressure measurements, this would correspond to a pressure over 4 MPa. Thus, the peak pressure inside the goat intervertebral disc seems to be higher than the peak pressure inside the human disc. This finding agrees with the fact that the bone density of the vertebra of goats is higher compared to humans, indicating higher stresses *in vivo* [23]. The differences might be explained by the fact that the forces on the goat spine are generated by muscles and ligaments surrounding the continuously bended spine. In the bipedal situation of humans, these compressive forces are lower and more dependent on activity and posture [14]. Furthermore, we used motion segments derived from young goats (age 4 years), and the osmotic pressure might therefore be higher compared to the adult human disc [22]. The goat model was used, since prior studies have shown that the absolute spinal forces in this animal are still comparable to that of humans [12, 23]. The mean value of axial load of 4,000 N, which we found that the current annulus closure system could withstand, provides a sufficient safety range. A

limitation of the current study is that we only performed maximum axial failure load testing prior to implantation and no duration testing. Given the short-term in vivo results, however, this would not have forecasted the failures. The number and multi-directionality of biomechanical test loadings that should be applied to match to the goat spines during 6 weeks in vivo will not easily be obtained in vitro.

Our ACDs were intended to allow evaluation of novel nucleus replacement therapies in animal models, and the results cannot easily be extrapolated to closure techniques of the AF in patients with disc herniation undergoing a discectomy. Current discectomy procedure was performed in a very standardised manner in healthy discs with fixed location and size in the lateral AF. This is in contrast to the human situation after a discectomy, where a very variable amount of the AF is damaged at the thin posterolateral part of the AF. For human AF closure, which should ultimately accompany a potential successful NP replacement, other closure techniques should be developed [5].

In conclusion, the current study found encouraging results with a novel annulus closure system in vitro and after 2 weeks in vivo. After 6-week follow-up, however, most implants revealed signs of severe plastic deformation and subsequent displacement. Although there was a tendency towards better results when combined with a nucleus replacement, these differences were not statistically significant. Further research on annulus closure devices, in order to allow the in vivo evaluation of nucleus replacement therapies, is therefore indicated. Current results also illustrate the importance of in vivo confirmation of results obtained by biomechanical experiments, especially in the field of annulus closure techniques.

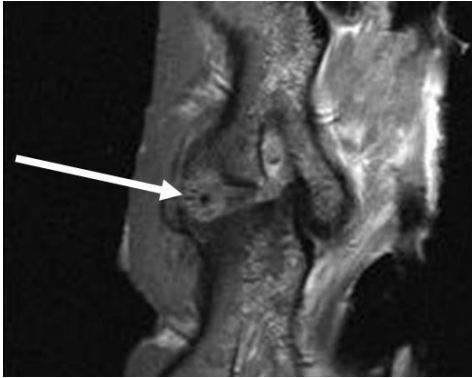

Figure 9: MRI image that shows that the annulus closure system is located in the centre of the endplate reaction (arrow), suggesting a causative role.

Acknowledgments

This study was supported by Arthro Kinetics AG (Esslingen am Neckar, Germany). The authors like to thank Klaas Walter Meyer, Paul Sinnige (both from the Department of Animal Experiment), Wouter Jurgens, MD (Department of Plastic and Reconstructive Surgery) and Robert Jan Kroeze, MD (Department of Oral Cell Biology) for their assistance in the surgeries and/or autopsies. Ger Vink and Jan Blom are acknowledged for taking care of the goats.

References

1. Ahlgren BD, Lui W, Herkowitz HN, Panjabi MM, Guiboux JP (2000) Effect of anular repair on the healing strength of the intervertebral disc: a sheep model. *Spine* 25(17):2165–2170
2. Albert HB, Kjaer P, Jensen TS et al (2008) Modic changes, possible causes and relation to low back pain. *Med Hypotheses* 70(2):361–368
3. Bajanes G, Perez A, Diaz M (2007) One year follow up of discectomy patients who received a mesh to repair the annulus fibrosus, vol 7. *Spine Arthroplasty Society*, Berlin
4. Bourgeault C, Beaubien B, Griffith S (2007) Biomechanical assessment of annulus fibrosus repair with suture tethered anchors, vol 7. *Spine Arthroplasty Society*, Berlin
5. Bron JL, Helder MN, Meisel HJ, van Royen BJ, Smit TH (2009) Repair, regenerative and supportive therapies of the annulus fibrosus: achievements and challenges. *Eur Spine J* 18(3):301–313
6. Bron JL, Koenderink GH, Everts V, Smit TH (2009) Rheological characterization of the nucleus pulposus and dense collagen scaffolds intended for functional replacement. *J Orthop Res* 27(5):620–626
7. Carragee EJ, Han MY, Suen PW, Kim D (2003) Clinical outcomes after lumbar discectomy for sciatica: the effects of fragment type and anular competence. *J Bone Joint Surg Am* 85-A(1):102–108
8. Choy DS (2000) Familial incidence of intervertebral disc herniation: an hypothesis suggesting that laminectomy and discectomy may be counterproductive. *J Clin Laser Med Surg* 18(1):29–32
9. Dormans KW, Krijnen MR, Geertsen S, van Essen GJ, Wuisman PI, Smit TH (2004) Telemetric strain measurements in an interbody fusion cage: a pilot goat study. In: *Proceedings of the 14th European Society of Biomechanics (ESB) conference*. 's-Hertogenbosch, Netherlands, p 224
10. Hansson E, Hansson T (2007) The cost-utility of lumbar disc herniation surgery. *Eur Spine J* 16(3):329–337
11. Hegewald AA, Ringe J, Sittinger M, Thome C (2008) Regenerative treatment strategies in spinal surgery. *Front Biosci* 13:1507–1525
12. Heuer F, Ulrich S, Claes L, Wilke HJ (2008) Biomechanical evaluation of conventional annulus fibrosus closure methods required for nucleus replacement. *Laboratory investigation. J Neurosurg Spine* 9(3):307–313
13. Kamaric E, Gorenek M, Vilendecic M, Eustacchio S, Trummer M, Eskinja N, Ledic D, Yeh O, Einhorn J, Lambrecht G (2006) Surgical factors affecting reherniation rate after lumbar microdiscectomy: effect of defect size and amount of disc removed. *Spine J* 16(5 Suppl 1):38S
14. Ledet EH, Tymeson MP, DiRisio DJ, Cohen B, Uhl RL (2005) Direct real-time measurement of in vivo forces in the lumbar spine. *Spine J* 15(1):85–94

15. Melrose J, Smith SM, Little CB et al (2008) Recent advances in annular pathobiology provide insights into rim-lesion mediated intervertebral disc degeneration and potential new approaches to annular repair strategies. *Eur Spine J* 17(9):1131–1148
16. Nachemson A (1965) The effect of forwards leaning on lumbar intradiscal pressure. *Acta Orthop Scand* 35:314–328
17. Nachemson A, Morris JM (1964) In vivo measurements of intradiscal pressure. Discometry, a method for the determination of pressure in the lower lumbar discs. *J Bone Joint Surg Am* 46:1077–1092
18. Ries MD, Pruitt L (2005) Effect of cross-linking on the microstructure and mechanical properties of ultra-high molecular weight polyethylene. *Clin Orthop Relat Res* 440:149–156
19. Sebastine IM, Williams DJ (2007) Current developments in tissue engineering of nucleus pulposus for the treatment of intervertebral disc degeneration. *Conf Proc IEEE Eng Med Biol Soc* 1:6400–6405
20. Sherman J, Cauthen J, Griffith S (2007) Pre-clinical evaluation of a mesh device for repairing the annulus fibrosus. *Spine Arthroplasty society*, Berlin
21. Shirazi-Adl A, Ahmed AM, Shrivastava SC (1986) Mechanical response of a lumbar motion segment in axial torque alone and combined with compression. *Spine* 11(9):914–927
22. Sivan S, Merkher Y, Wachtel E, Ehrlich S, Maroudas A (2006) Correlation of swelling pressure and intrafibrillar water in young and aged human intervertebral discs. *J Orthop Res* 24(6):1292–1298
23. Smit TH (2002) The use of a quadruped as an in vivo model for the study of the spine—biomechanical considerations. *Eur Spine J* 11(2):137–144
24. Wilke HJ, Heuer F, Neidlinger-Wilke C, Claes L (2006) Is a collagen scaffold for a tissue engineered nucleus replacement capable of restoring disc height and stability in an animal model? *Eur Spine J* 15(Suppl 3):S433–S438
25. Wilke HJ, Neef P, Caimi M, Hoogland T, Claes LE (1999) New in vivo measurements of pressures in the intervertebral disc in daily life. *Spine* 24(8):755–762
26. Yeung AT, Yeung CA (2007) Minimally invasive techniques for the management of lumbar disc herniation. *Orthop Clin North Am* 38(3):363–372

Addendum 1

Techniques and instruments

Development of the model and instruments

All instruments were developed to be used via for minimal invasive surgery of the goat lumbar spine. According to known anatomical dimensions of the goat IVD, a real sized Perspex model of the goat IVD was made (Fig 1A). Since a lateral surgical approach of the spine was intended, the IVD model has a hole at one side laterally (Fig 2B). The model was used as a guide for further development of the instruments. The first instrument is a guide wire designed to puncture the lateral side of the IVD (Fig 2A, left). Position of the tip of the guide wire can be monitored using the C-arm during surgery. Next, is a series of tubes with ascending diameter that can be introduced over the guide wire to gradually increase the size of the AF defect (Fig 2). The largest tube has an inner diameter of 2.6 mm en outer diameter of 3 mm. After this last tube is introduced into the IVD, the guide wire and other tubes are removed. All other instruments and implants are designed to fit through this largest tube.

The next step is to evacuate to NP. The rongeurs and other instruments are shown in figure 3. After the NP is evacuated, the NP replacement material can be introduced through the tube. For the *in vivo* study, the NP space was filled with a highly dense collagen scaffold, which was also shaped to fit through the tube (length 50 mm, volume ~0.27 cm³) (Fig 4). The preparation and characteristics of this collagen matrix (NuRes, Arthro Kinetics AG, Esslingen, Germany) has been described in chapter 2 [5]. The chosen density was 25 % w/w of collagen, which has a stiffness comparable to the native NP [5]. Finally, the size of the AF defect, which was consistent with the outer size of the largest tube, was filled with a custom made annulus closure device that has been described in chapter 6 (Fig 5) [6]. Unfortunately, the ACD could not be introduced through the tube and was inserted immediately after removal of the tube. All implants had been sterilized before by γ -irradiation.

Figure 1: Real size Perspex model of the goat IVD used for the development of the NP replacement model. The Perspex model has a hole at one size laterally (B), which is consistent with place of the AF defect using the posterolateral surgical approach.

Figure 2: shows the instruments intended to make a standardized defect in the AF. At the left (A) is a guide wire used to make the initial defect in the AF. Then, the tubes are inserted over the wire (B) to gradually increase the size of the defect. The largest tube has an outer diameter of 3 mm.

Figure 3: Instruments used for evacuation of native NP tissue (A). The instruments are designed to fit through the largest tube (B).

Figure 4: Images showing how the collagen implant is inserted into the Perspex model via the largest tube. The collagen implant is delivered in a similar tube as the tube in the AF and is connected to the back of the latter (A). A stamp is used to push the collagen from the tube into the disc space (B,C). In image D shows the full implant (50 mm) inside the Perspex model.



Figure 5: The ACD's that used to close the defect in the AF after the collagen implant is inserted.

In current addendum we described the development of a NP replacement model in order to evaluate scaffold materials via minimal invasive surgery in goats. The model and instruments were tested in a pilot study in vivo using high density collagen implants to replace the NP. Although the model was designed to be used for minimal invasive surgery, an open approach was used for the pilot study. The open approach allowed visualization of the AF defect, ascertained correct insertion of the collagen implant and excluded the learning curve necessary for minimal invasive spinal surgery. Furthermore, the ACD's could not be inserted via the same tube used for NP evacuation and the collagen implant, which is only one among several limitations of the devices (see chapter 6). Overall, the standardized NP replacement model turned out to be feasible in vivo. Clinically, the surgeries were well tolerated by the animals and no complications were observed.

Addendum 2

Nucleus implant evaluation

Introduction

In chapter 6 an *in vivo* goat study was presented to evaluate annulus closure devices (ACD's). In this study a collagen nucleus implant was inserted in addition to an ACD at one level in every of the ten goats. Since chapter 6 was mainly directed to the development of a suitable ACD, no evaluation of the collagen implants was performed. Although the number of animals and the short term follow up in this study will not allow any firm conclusions on the collagen, it is the first large animal nucleus replacement *in vivo* study reported till date in literature. In this second addendum to chapter 6 we therefore perform an analysis of the results of the collagen scaffolds that were implanted in addition to the ACD's. The addendum includes histologic and radiological (disc height index and MRI) analysis of the levels treated with a collagen implant. As described in chapter 6, 2 of the goats were terminated after 2 weeks and 8 goats after 6 weeks of follow-up.

Methods

Histology

Intervertebral discs were sectioned in 3 mm slices using a band saw (Exakt, Norderstedt, Germany). Digital photographs of all paramidsagittal slices were taken. Before further processing, slices were carefully inspected for the presence of dense collagen, any tissue reaction, and for the position of the ACD. One paramidsagittal slice was fixed in 10% neutral buffered formalin, decalcified, paraffin-embedded, sectioned to 7 μ m section and stained with haematoxylin and eosin (H&E). Alcian Blue- Periodic Acid Schiff (AB-PAS) staining was performed on adjacent sections. The pH of the AB used for the staining was 1.0. All sections were screened for the presence of dense collagen and tissue reactions. Also, the number of cells was counted and averaged in 5 randomly selected fields of view (magnification x 20) of the NP of each disc.

IVD height measurements

Before and after each surgery and before autopsy, standardized lateral lumbar radiographs were made. The X-rays were analysed digitally using image analysis software (Centricity Radiology Web, GE Medical Systems, Milwaukee, WI, U.S.A.). The Disc Height Index (DHI) was calculated by dividing the average IVD height by the average adjacent caudal vertebral body height, as described previously [11,

13, 17]. DHI measurements were performed by two scorers (JB & Remco Sonnega) on two separate occasions.

Magnetic Resonance Imaging

After harvesting the lumbar spines, MRI scans were made using a 1.5 Tesla clinical imager (Symphony Quantum, Siemens AG Medical Solutions, Erlangen, Germany). Sagittal sections were made using a T2-weighted spin echo sequence, a turbo factor 5 and a spine array coil (time to repetition (TR): 3000msec., time to echo (TE): 85 msec., field of view 200, matrix of 118x384, and a slice thickness of 3 mm with a 10% gap).

Statistics

To calculate differences between different implant groups, Student's unpaired T-test was used.

Results

Macroscopic and histological evaluation

Macroscopy revealed that the dense collagen was still present in the IVD space, but not yet integrated in the NP tissue after 6 weeks (Figure 1). This resulted in the loss of the collagen material during sawing and processing for histology. Microscopic screening of the coupes for the presence of the collagen scaffold did not reveal any remnants. As in all experimental segments in this study the NP had been removed, the macroscopic and microscopic grading scores that have been developed for disc degeneration do not apply. All treated levels revealed unilateral damage to the AF (Fig 2a) and damage to the NP due to the discectomy (Fig 2b & d), compared to the control levels (Fig 2d). Two segments with adverse reactions were observed (Fig 3 & 4). The first reaction was at level treated with an ACD alone (Fig 3). The macroscopic picture of this IVD shows destruction of the upper endplate and the formation of an osteophyte at the side of the ACD (Fig 3a). The ACD itself is destructed and dislocated. HE staining of the endplate confirms the destruction and the invasion inflammatory cells reveals an extensive immunological reaction (Fig 3b). The other adverse reaction is observed in a level treated with a collagen implant and an ACD (Fig 4). Here the destruction involves the NP, both endplates and the AF at the ACD side (Fig 4a). AB-PAS staining of the

NP reveals the absence of the typical –low cellular- NP tissue but instead a remarkable increased cellularity and areas of necrotic debris (Fig 4b). HE-stained pictures of the tissue around the ACD clearly show that the reaction is centered round this implant. To analyse the regenerative effect of the different procedures, the density of cells per field view was analysed in all NPs. The two discs that demonstrated an inflammatory reaction with a dramatic increased cellularity were discarded from this analysis. The results of the cell count after 6 weeks follow-up are shown in figure 7. The average cell number is between 22-26 (per 20x field) and no statistical different numbers are observed between different groups. The control group has the lowest cell number, whereas the ACD reveals the highest.

Disc height index:

The results of the DHI measurements after 2 and 6 weeks follow-up were compared to the pre-operative DHI (Fig 5). As expected, the control levels did show not any significant change. After two weeks, the levels that were treated with discectomy alone had a significant lower DHI compared to the untreated control levels ($P < 0.05$). After 6 weeks, the levels treated with an ACD stand alone showed a significant decrease in DHI ($P < 0.05$) compared to untreated control levels. The levels treated with either a collagen implant (with ACD) or a discectomy alone also showed a decrease in DHI, but this was not significant ($P=0.22$ and $P=0.055$ respectively). The two levels that revealed endplate destruction (see below) were excluded from DHI analysis. On the radiographs taken directly postoperatively, the control levels showed a significant increased DHI compared to pre-operative, whereas the other levels did not show any significant change (Fig 6). The control levels had also a significant higher DHI compared to the discectomy ($P= 0.006$) and ACD ($P= 0.04$), but not to the NP implant level ($P= 0.13$).



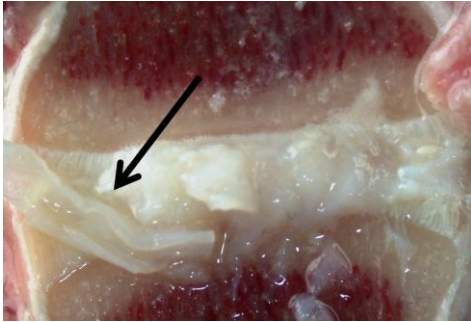

Figure 1: Macroscopic image of a paramidsagittal slice of an IVD treated with a collagen implant (6 weeks follow-up) directly after sawing. The collagen implant (arrow) is still visible and clearly lacks adherence to the remainder NP tissue resulting in the loss of the material during preparation

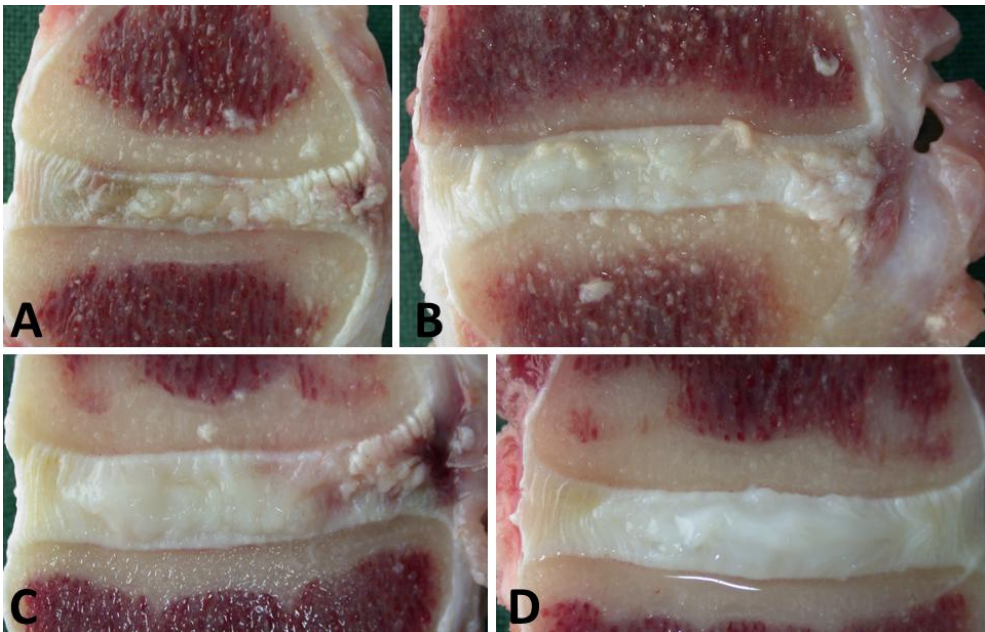

Figure 2: A: Macroscopic image of an IVD treated with discectomy. The scar tissue is still evident after 6 weeks of follow up., B: IVD treated with a collagen implant and ACD (not visible). The collagen material is still visible (beige) as it loosely lies between the remnants of the NP (white), C: IVD treated with an ACD alone clearly showing scar tissue and a damaged AF at the operation side. The damaged ACD itself is partly visible at the left of the picture exterior of the scar tissue, D: image of a control level showing typical healthy NP tissue in the absence of AF damage.

Figure 3 (next page): Macroscopic (A) and microscopic (B, stain: HE, magnification x10) image of an endplate reaction is a level treated with an ACD alone after 6 weeks of follow-up. An osteophyte has been formed at the side of the ACD, which itself is destructed and dislocated visible outside the AF. The microscopic image shows that the endplate structure is being destroyed by extensive cell infiltration >>

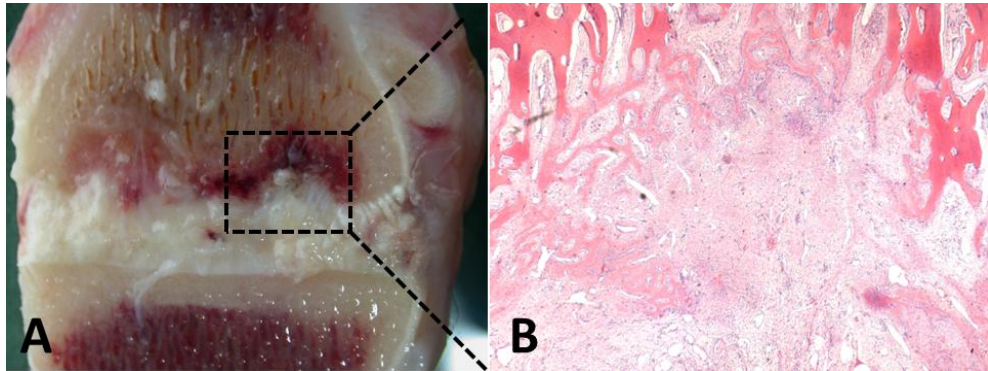

Figure 3

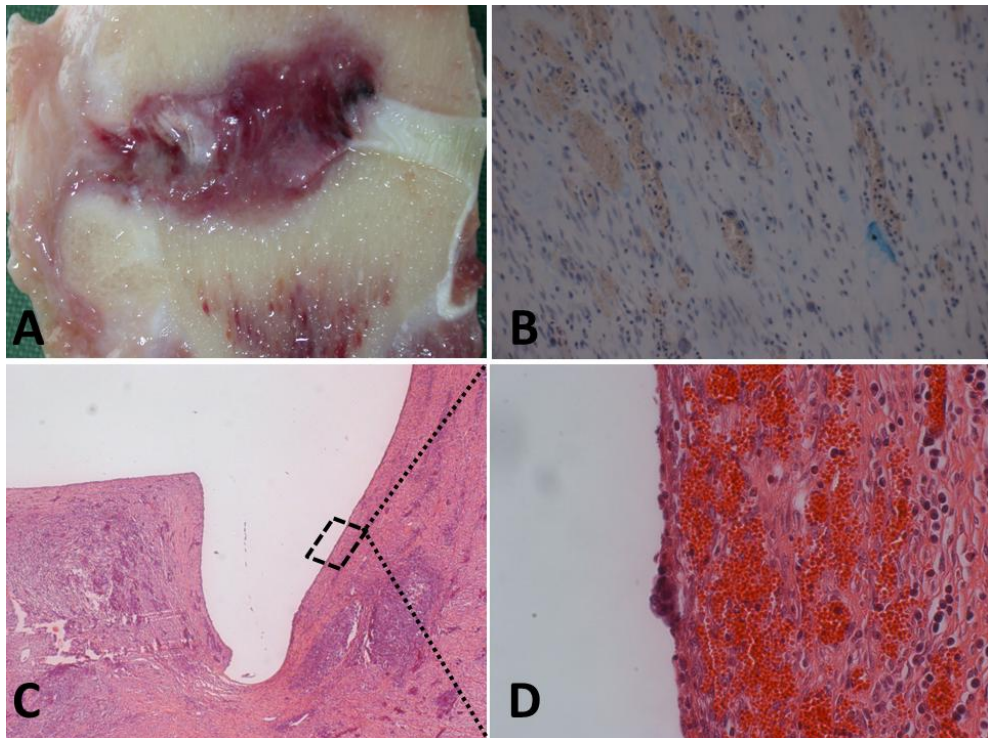

Figure 4: A: macroscopic image of an IVD treated with a collagen implant and ACD after 6 weeks follow-up showing destruction of both endplates and the AF at the ACD side, B: Microscopy of the NP (AB-PAS, magnification x20) reveals that the normal tissue is replaced by a cellular reaction with areas of necrotic debris, C&D : Microscopic images (Stained HE, magnification x5 (C) and x20 (D)) of the border of the ACD implant (not present itself after fixation) reveals an extremely cell rich reaction located around the implant. Giant cells are present (D) indicating cellular reaction to breakdown the ACD by phagocytosis.

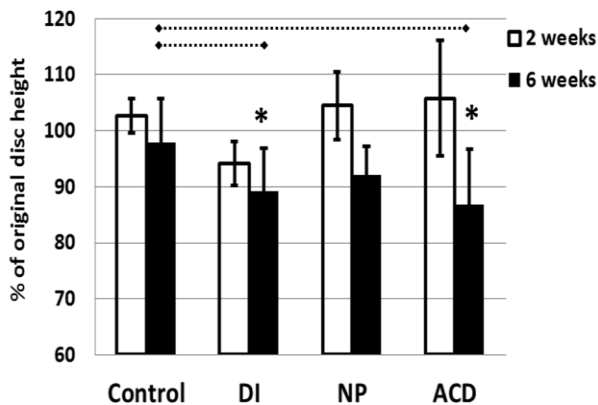

Figure 5: Results of the DHI measurements after 2 and 6 weeks, compared to pre-operative values. No significant differences are found after 2 weeks. After 6 weeks, the levels treated with a discectomy and an ACD alone show a significantly lower DHI compared to the control levels ($P<0.05$). The levels treated with the collagen implant show a non-significant decreased DHI compared to the control levels.

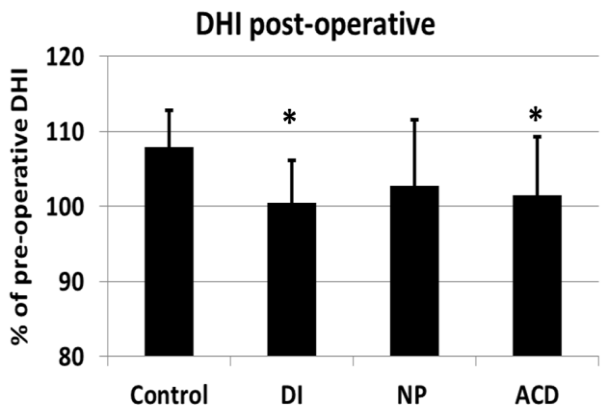

Figure 6: The differences of the DHI directly post-operative compared to pre-operative values (included are all 10 goats). Interestingly, the control levels show a significant higher DHI post-operative compared to pre-operative. The DHI of the other levels show no significant changes per operative. The DHI of the DI en ACD levels, however, is postoperatively significantly lower than the control levels ($P<0.05$).

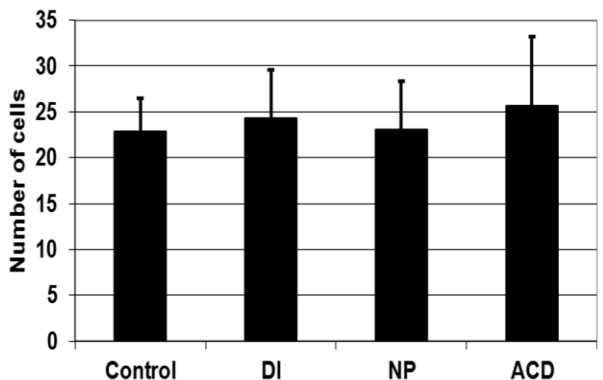

Figure 7: A graphic representing the average cell numbers of 5 random cell counts (magnification x20) of the NP after 6 weeks. The highest cell number is found for the levels treated with an ACD (25.7), whereas the lowest number is found in the control levels (22.9). However, these findings are not statistically significant. The two levels at which a tissue reaction was found, were excluded from the measurements

MR Imaging:

MRI images of all levels in all goats after 6 weeks are shown in Figure 8. The collagen implants are not visible on the MRI. Two segments showed an adverse reaction: level one segment treated with an ACD alone the lower endplate is involved and in a segment treated with an NP both endplates show extensive destruction. Besides the two reactions described above, MR images do not reveal any major differences between the treatments.

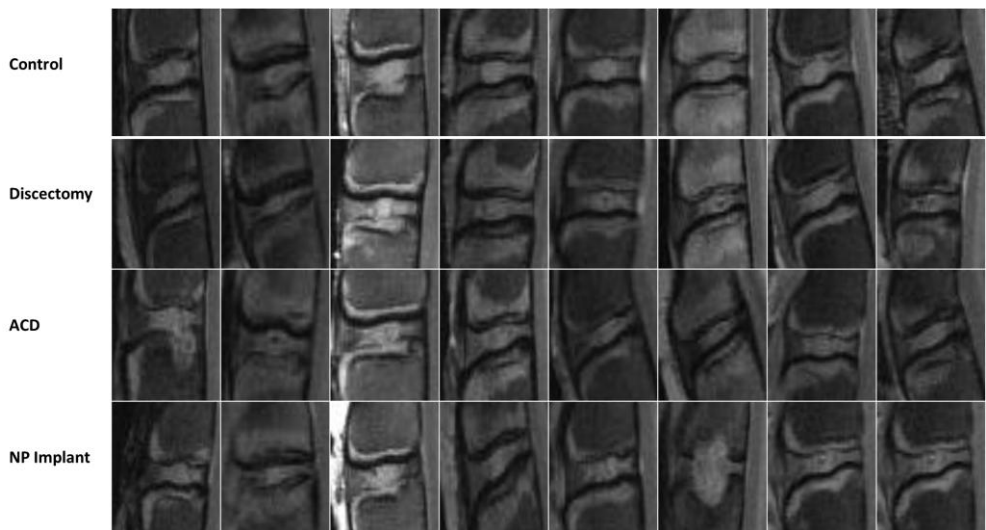

Figure 8: *Sagittal MR images of all levels after 6 weeks follow-up. The first image of the ACD series and the sixth image of the NP implant series reveal a tissue reaction. The first case only one endplate is destructed, whereas both endplate are involved the latter.*

Discussion

Macroscopic evaluation of the IVD's revealed that the dense collagen was not yet integrated in the matrix of the NP (Fig 1). Collagen breakdown in the IVD is dependent on the remodeling and turnover capacity of the native cells. Since the number of natives cells in NP tissue is low and cell turnover only slow [21], this capacity is limited. [7]. The breakdown of collagen can be dramatically increased under certain circumstances including inflammation and malignancy [7]. Currently we did not observe an increase in the number of NP cells in the

IVD's treated with collagen (Fig 4), thus excluding major inflammation. The high density of the collagen (25% w/w), achieved by plastic compression, has a stiffness comparable to native NP tissue [5] but also results in a further decreased remodeling speed due to the restricted cell invasion and migration (chapter 4).

The DHI of the dissected IVD's could be preserved by implantation of a DCS compared to untreated control levels after 6 weeks (Fig 5). The levels treated with a discectomy or ACD alone showed a significant decrease in DHI. This suggests that the collagen implant is capable of restoring local resistance to hydrostatic and compressive forces. Of course, this greatly depends on containment capacity of the ACD's that is used. Current ACD's were already described to be suboptimal (only sufficient at in 2 out of 8 goats at 2 levels, partially sufficient[6] at 5 levels and insufficient[6] at 1 level). The (untreated) control levels showed a significant higher DHI directly post-operative compared to pre-operative. These differences may be due to the decreased hydrostatic pressure in the IVD's during surgery due to the administration of muscle relaxants and lying position. In contrast to the ACD and discectomy levels, the IVD's treated with the collagen implants did not show a significant difference in DHI directly post-operative compared to the control levels. In the first pilot study we showed that the ACD's do perform well in containing the collagen implants during the first two weeks (see also: [6]). The latter may be the reason that the levels with NP implant the pressure is (partly) restored directly post-operatively. Unsterilized dense collagen has the capacity to absorb water from the surrounding tissues resulting in swelling of the scaffolds. Current scaffolds, however, were sterilized by γ -irradiation and this results in an increase in the number of cross links and chain scission in the collagen matrix, both blocking the swelling potential [5]. From a practical point of view the latter is unfortunate, since the swelling capacity could have attributed to the hydrostatic pressure.

Several radiological and histological grading systems for grading disc degeneration have been proposed [11, 13, 18, 24]. These grading systems however, have very limited value for a NP replacement model. For example, MRI grading systems rely on the signal intensity of the NP on T2-weighted images, reflecting water content. The healthy NP is a proteoglycan-rich matrix with a high capacity to retain water. Degeneration results in a reduction in proteoglycan content within the NP, with a

subsequent reduction in water content. These changes facilitate a MRI based classification system [18]. In the current study however, the NP tissue was replaced by a dense collagen scaffold, which has a much lower water content compared to the proteoglycan-rich NP matrix. Perhaps MRI based grading could become useful for longer follow-up periods, when the collagen becomes replaced by native NP tissue. Currently, the DHI measured on plain lateral radiographs turned out to be more useful, but MRI did show its suitability in revealing the two tissue reactions. Also histological grading systems proved not useful in this study. These score systems use the NP, AF and endplates to grade degeneration [24]. In the current study the NP and AF were both damaged by the discectomy, always resulting in low scores. The endplates did not reveal abnormalities, except the two levels with adverse reactions on the ACD. Again these grading systems could gain some relevance during longer follow-up when treated levels will regenerate or otherwise progress to extensive degeneration with subsequent changes.

We did measure the cell number in the NP tissue, which was not statistically different between the various groups. Degeneration is accompanied by decreased cellularity, whereas inflammatory responses on the implanted material would be associated with increased cellularity. Both however, were not observed. The cell numbers that were found (20-25 cells/field, Fig 7) are comparable to earlier observations (average 17.1) at our department (Hoogendoorn et al, data submitted).

In conclusion, although the dense collagen scaffolds showed to preserve disc height till six weeks after discectomy, the results were negatively influenced by insufficient annulus closure and the lack of appropriate scoring systems. Before the model can be used for studies with longer follow up periods or other scaffolds, optimization of the ACD and the development of grading systems designed for NP replacement are crucial.

Acknowledgment

The authors like to thank Remko Sonnega, MD for his attributions to the disc height measurements.

References to the addenda

1. Atlas SJ, Keller RB, Wu YA, Deyo RA, Singer DE (2005) Long-term outcomes of surgical and nonsurgical management of lumbar spinal stenosis: 8 to 10 year results from the maine lumbar spine study. *Spine* 30(8):936-943.
2. Atlas SJ, Keller RB, Wu YA, Deyo RA, Singer DE (2005) Long-term outcomes of surgical and nonsurgical management of sciatica secondary to a lumbar disc herniation: 10 year results from the maine lumbar spine study. *Spine* 30(8):927- 935.
3. Battie MC, Videman T (2006) Lumbar disc degeneration: epidemiology and genetics. *J Bone Joint Surg Am* 88 Suppl 2:3-9.
4. Bron JL, Helder MN, Meisel HJ, van Royen BJ, Smit TH (2009) Repair, regenerative and supportive therapies of the annulus fibrosus: achievements and challenges. *Eur Spine J* 18(3):301-313.
5. Bron JL, Koenderink GH, Everts V, Smit TH (2008) Rheological characterization of the nucleus pulposus and dense collagen scaffolds intended for functional replacement. *J Orthop Res*.
6. Bron JL, van der Veen AJ, Helder MN, van Royen BJ, Smit TH (2010) Biomechanical and in vivo evaluation of experimental closure devices of the annulus fibrosus designed for a goat nucleus replacement model. *Eur Spine J* 19(8):1347-1355.
7. Everts V, van der ZE, Creemers L, Beertsen W (1996) Phagocytosis and intracellular digestion of collagen, its role in turnover and remodelling. *Histochem J* 28(4):229-245.
8. Ganey T, Libera J, Moos V *et al.* (2003) Disc chondrocyte transplantation in a canine model: a treatment for degenerated or damaged intervertebral disc. *Spine* 28(23):2609-2620.
9. Haugen AJ, Grovle L, Brox JJ *et al.* (2011) Estimates of success in patients with sciatica due to lumbar disc herniation depend upon outcome measure. *Eur Spine J*.
10. Hegewald AA, Ringe J, Sittlinger M, Thome C (2008) Regenerative treatment strategies in spinal surgery. *Front Biosci* 13:1507-1525.
11. Hoogendoorn RJ, Helder MN, Kroeze RJ *et al.* (2008) Reproducible long-term disc degeneration in a large animal model. *Spine (Phila Pa 1976)* 33(9):949-954.
12. Hoogendoorn RJ, Lu ZF, Kroeze RJ *et al.* (2008) Adipose stem cells for intervertebral disc regeneration: current status and concepts for the future. *J Cell Mol Med* 12(6A):2205-2216.
13. Hoogendoorn RJ, Wuisman PI, Smit TH, Everts VE, Helder MN (2007) Experimental intervertebral disc degeneration induced by chondroitinase ABC in the goat. *Spine (Phila Pa 1976)* 32(17):1816-1825.
14. Humzah MD, Soames RW (1988) Human intervertebral disc: structure and function. *Anat Rec* 220(4):337-356.
15. Katz JN (2006) Lumbar disc disorders and low-back pain: socioeconomic factors and consequences. *J Bone Joint Surg Am* 88 Suppl 2:21-24.

16. Kim JM, Lee SH, Ahn Y *et al.* (2007) Recurrence after successful percutaneous endoscopic lumbar discectomy. *Minim Invasive Neurosurg* 50(2):82-85.
17. Lu DS, Shono Y, Oda I, Abumi K, Kaneda K (1997) Effects of chondroitinase ABC and chymopapain on spinal motion segment biomechanics. An in vivo biomechanical, radiologic, and histologic canine study. *Spine (Phila Pa 1976)* 22(16):1828-1834.
18. Masuda K, Aota Y, Muehleman C *et al.* (2005) A novel rabbit model of mild, reproducible disc degeneration by an anulus needle puncture: correlation between the degree of disc injury and radiological and histological appearances of disc degeneration. *Spine (Phila Pa 1976)* 30(1):5-14.
19. Nellensteijn J, Ostelo R, Bartels R *et al.* (2010) Transforaminal endoscopic surgery for symptomatic lumbar disc herniations: a systematic review of the literature. *Eur Spine J* 19(2):181-204.
20. Postacchini F, Postacchini R (2011) Operative management of lumbar disc herniation : the evolution of knowledge and surgical techniques in the last century. *Acta Neurochir Suppl* 108:17-21.
21. Risbud MV, Schipani E, Shapiro IM (2010) Hypoxic regulation of nucleus pulposus cell survival: from niche to notch. *Am J Pathol* 176(4):1577-1583.
22. Suk KS, Lee HM, Moon SH, Kim NH (2001) Recurrent lumbar disc herniation: results of operative management. *Spine* 26(6):672-676.
23. Swartz KR, Trost GR (2003) Recurrent lumbar disc herniation. *Neurosurg Focus* 15(3):E10.
24. Thompson JP, Pearce RH, Schechter MT *et al.* (1990) Preliminary evaluation of a scheme for grading the gross morphology of the human intervertebral disc. *Spine (Phila Pa 1976)* 15(5):411-415.
25. Yeung AT, Yeung CA (2007) Minimally invasive techniques for the management of lumbar disc herniation. *Orthop Clin North Am* 38(3):363-372.